Chest & Back Muscles, Shoulder Muscles, and Upper Extremities Muscles

Muscles of the back



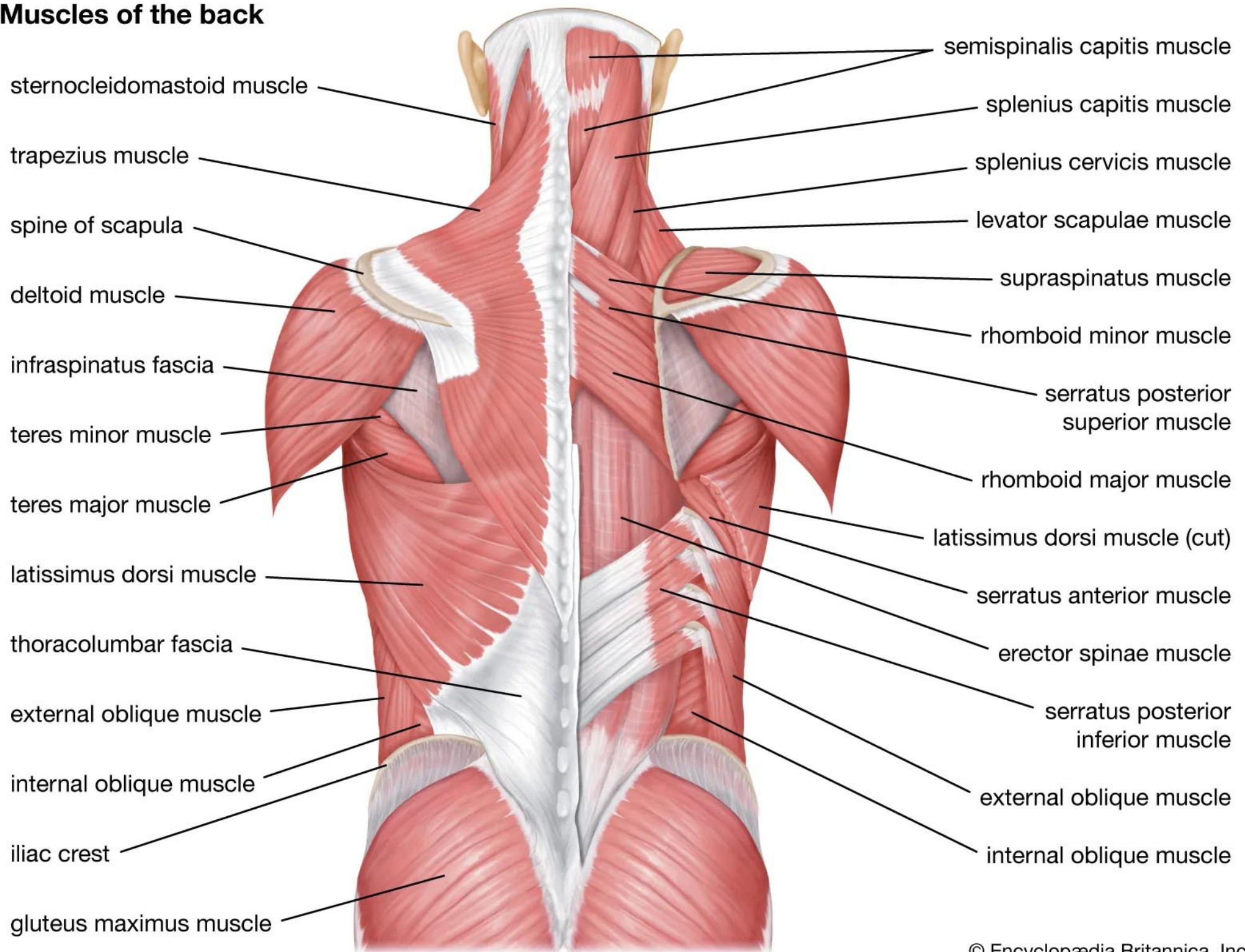

Muscles of the back

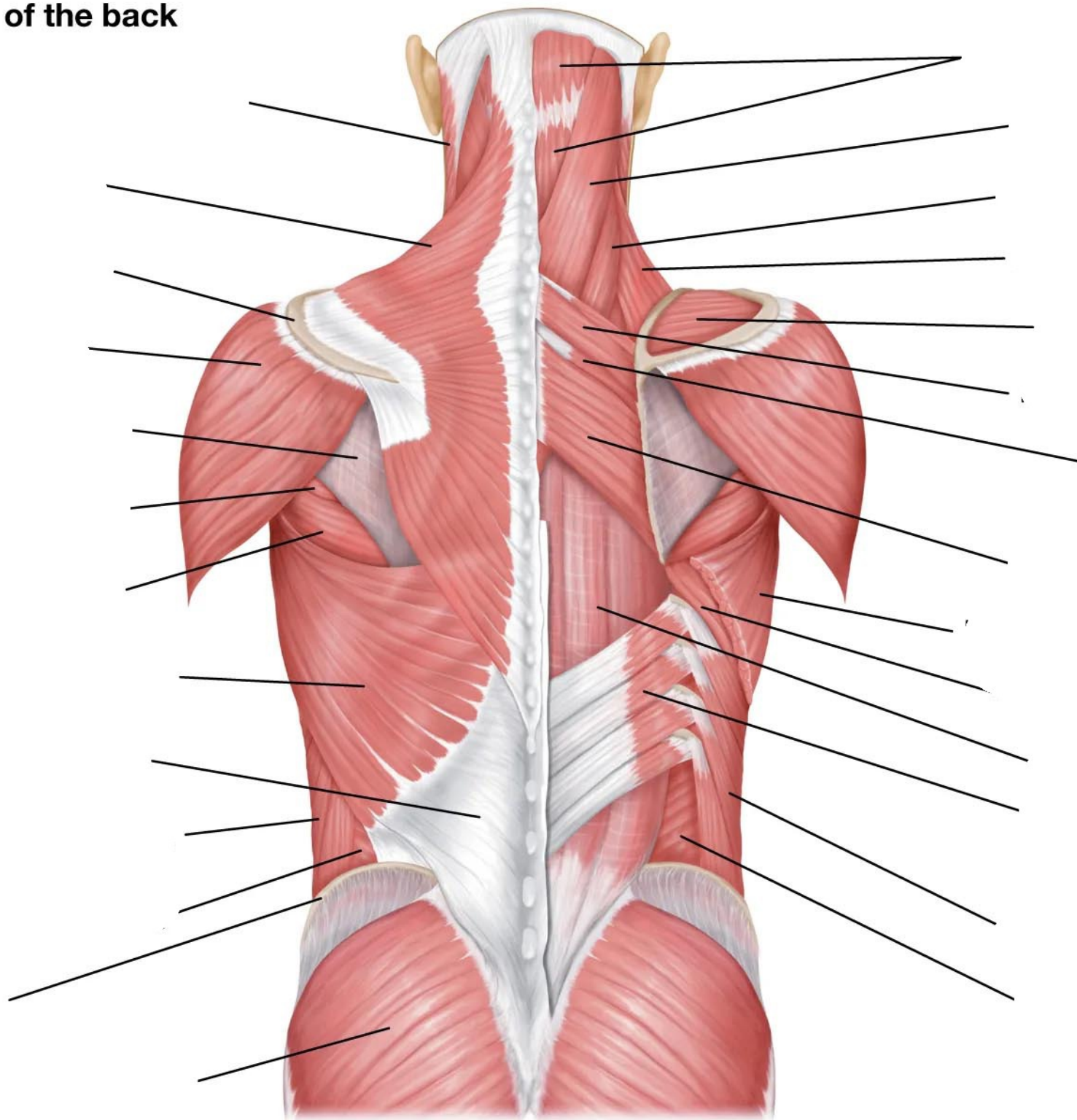

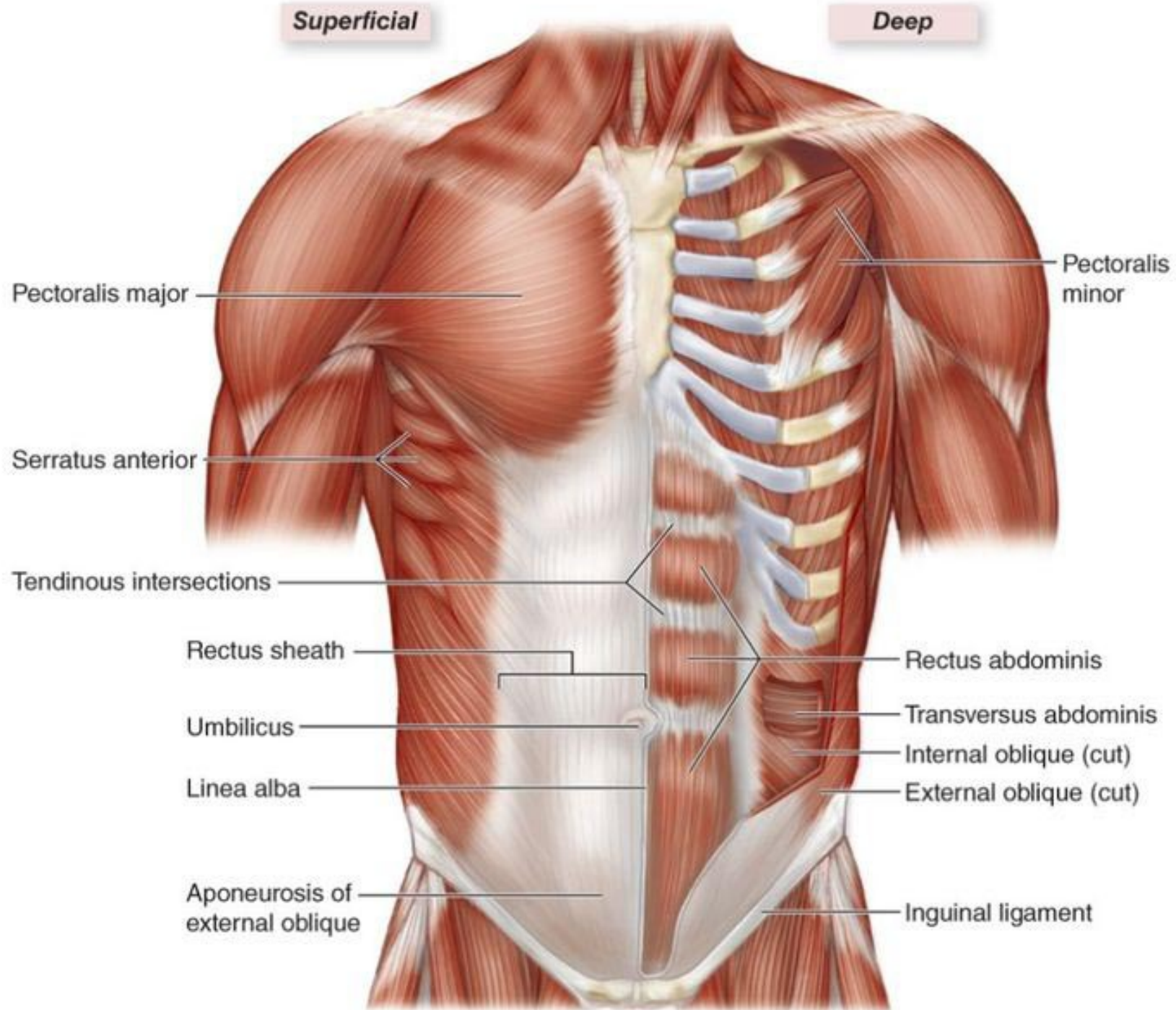

(a) Anterior view

Superficial

Deep



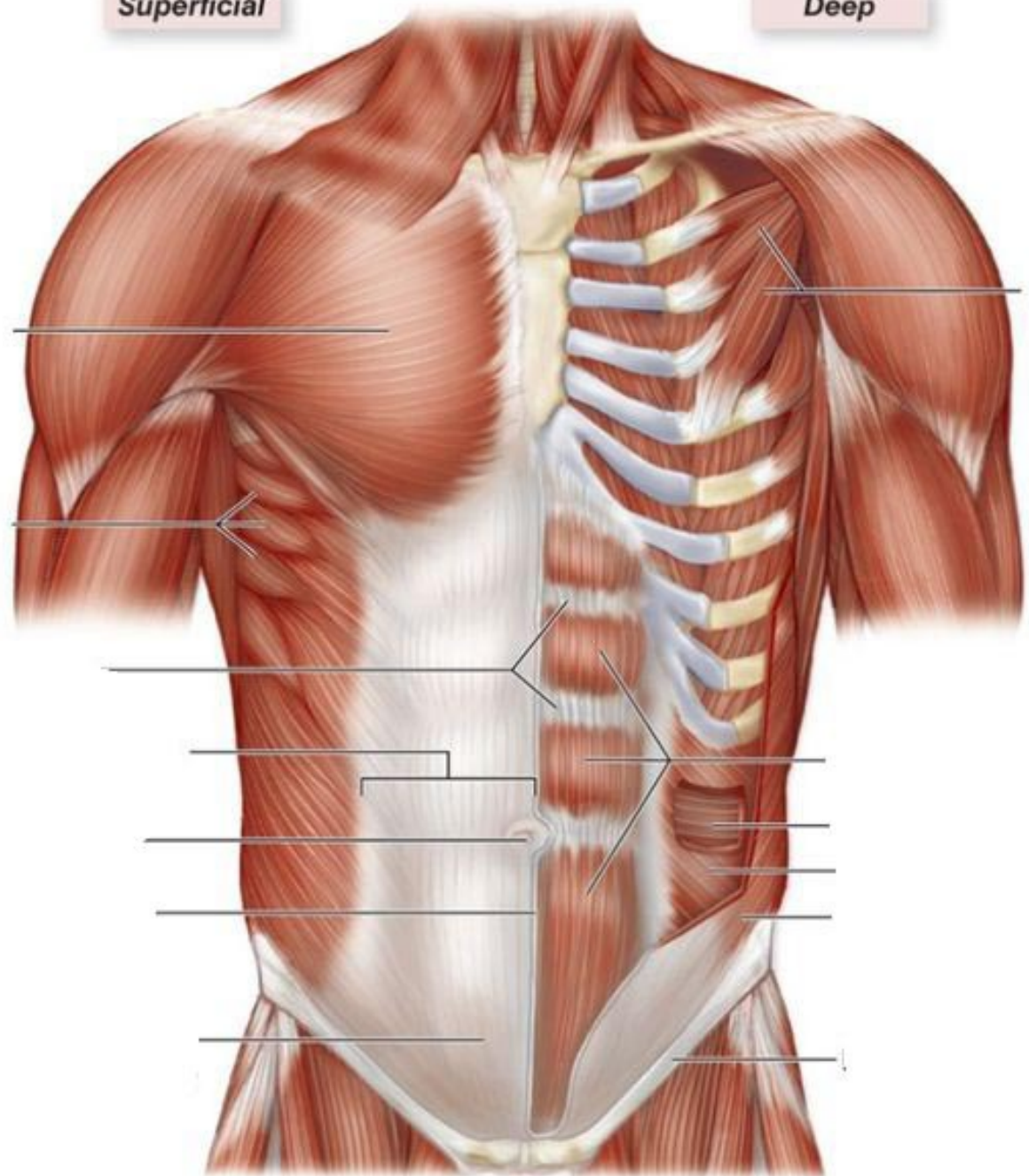

(a) Anterior view

