# Muscles of the Abdomen / Muscles of the Pelvis, Buttocks, and Lower Limb



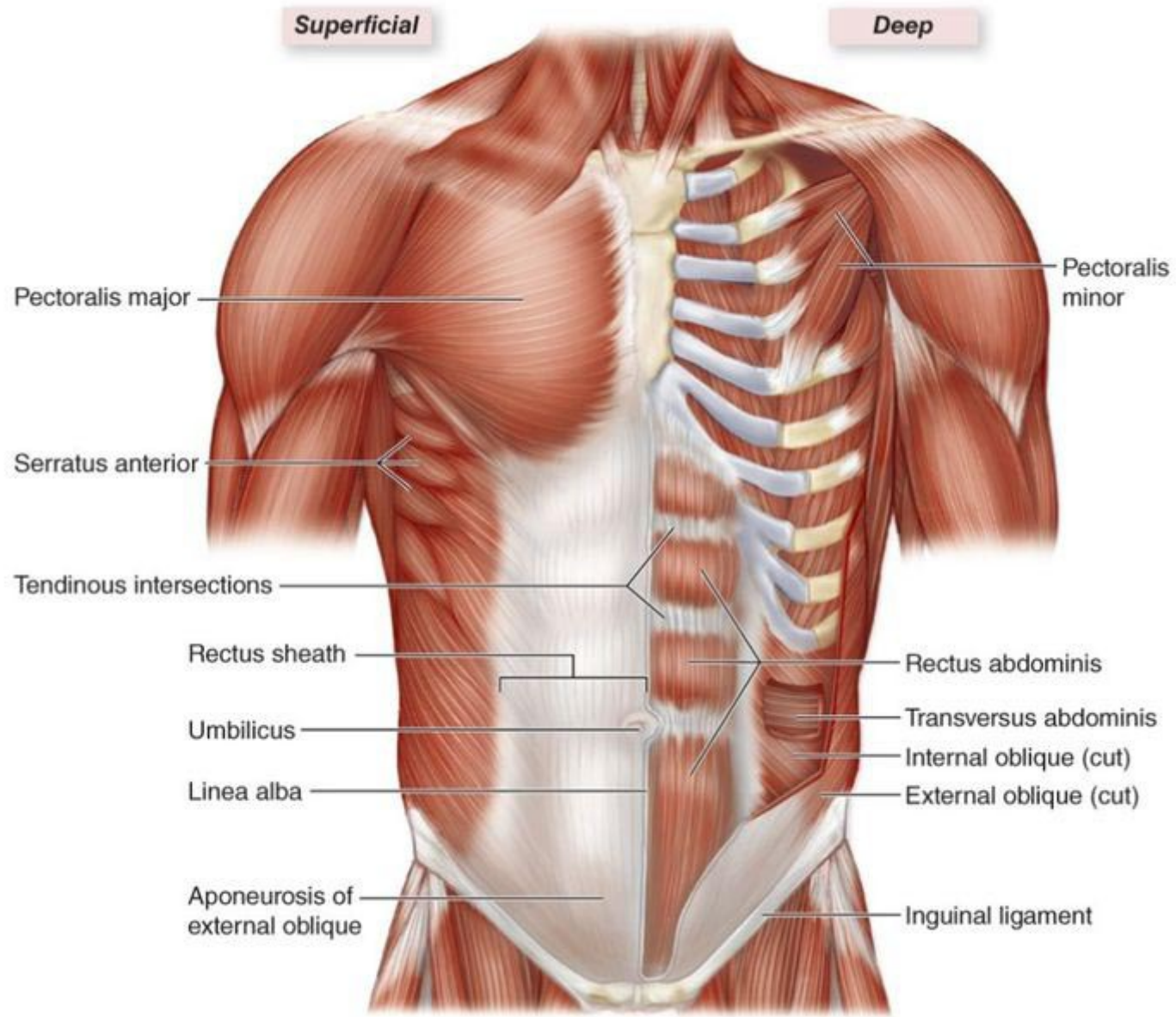

**Superficial**

**Deep**

Pectoralis major

Pectoralis minor

Serratus anterior

Tendinous intersections

Rectus sheath

Rectus abdominis

Umbilicus

Transversus abdominis

Linea alba

Internal oblique (cut)

External oblique (cut)

Aponeurosis of external oblique

Inguinal ligament

**(a) Anterior view**



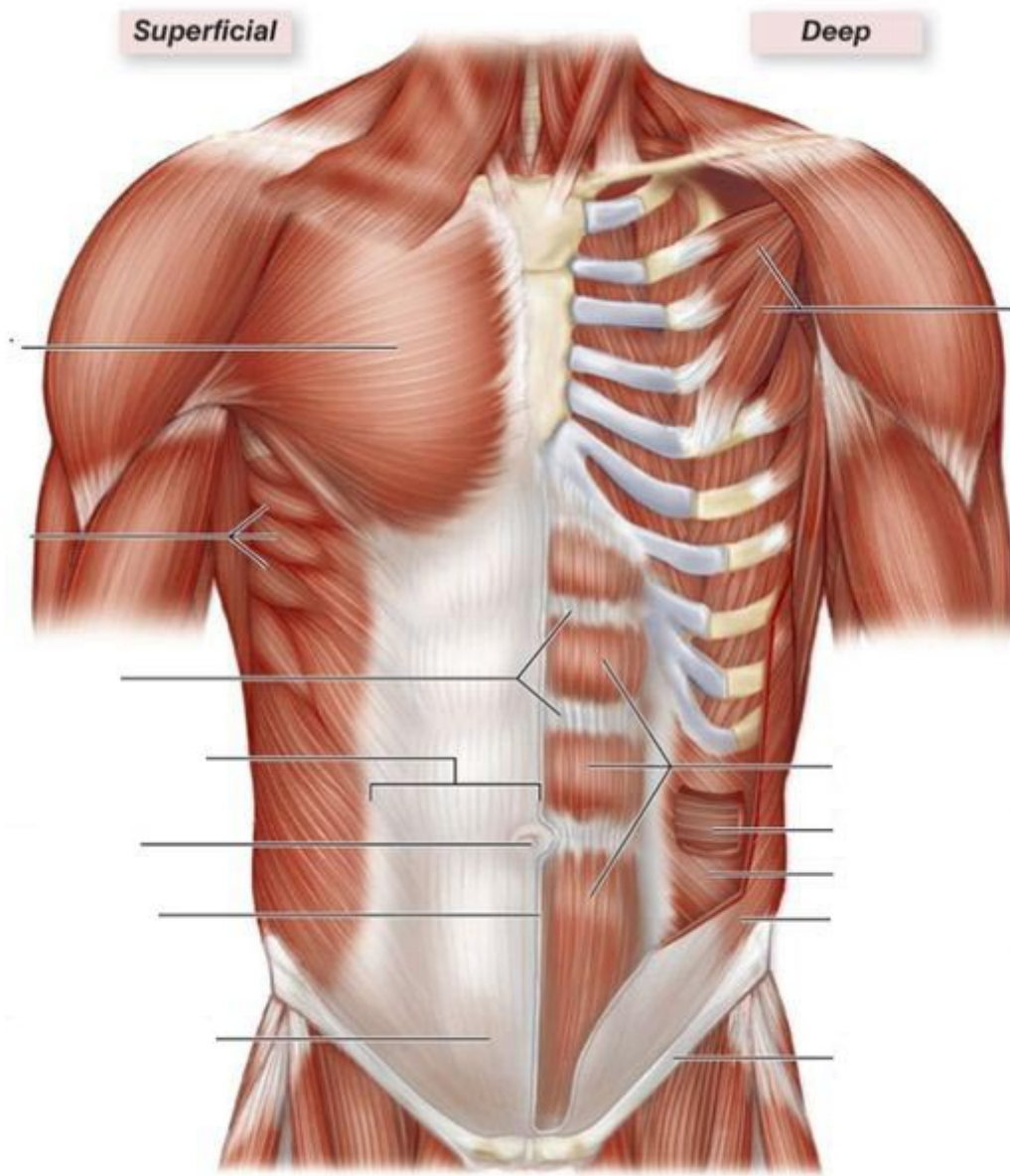

Superficial

Deep

(a) Anterior view



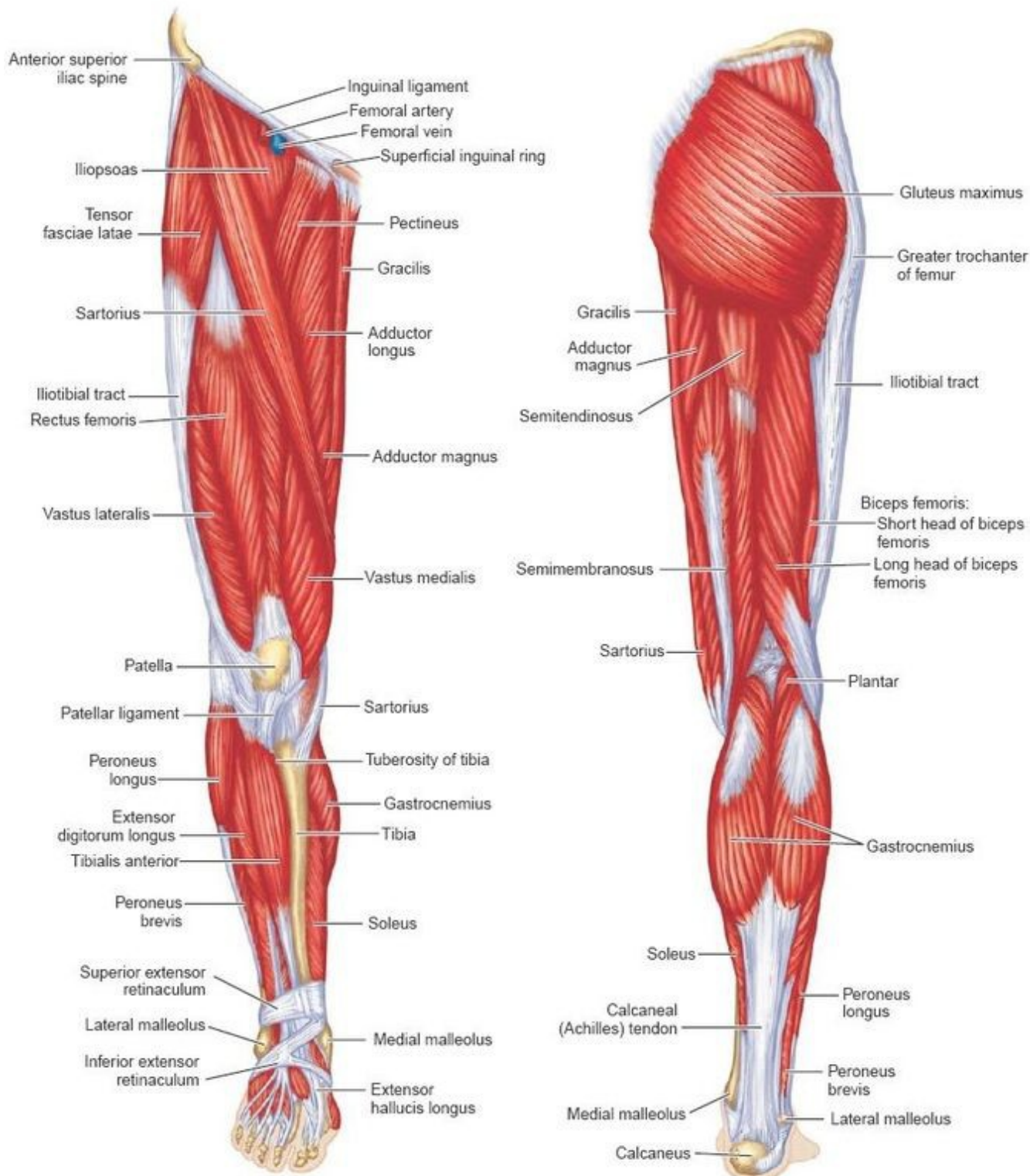

ANTERIOR

POSTERIOR





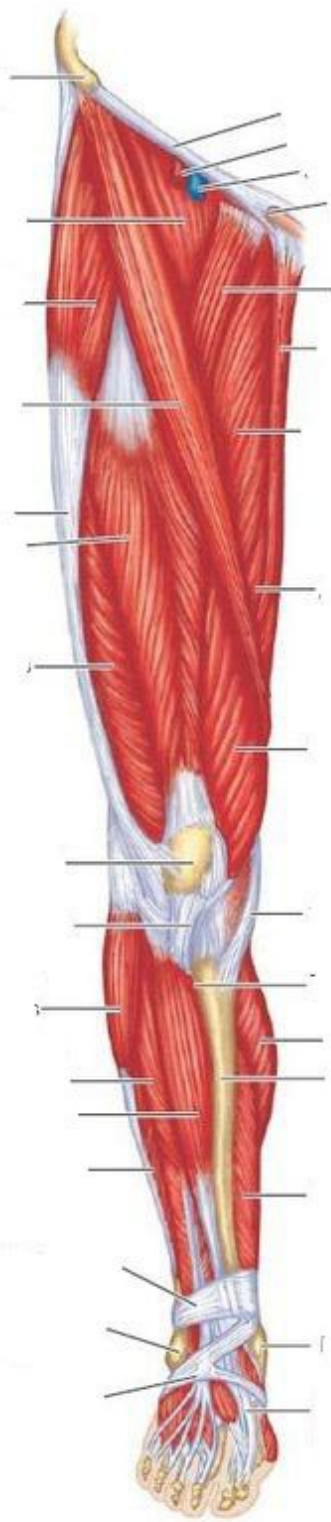

ANTERIOR



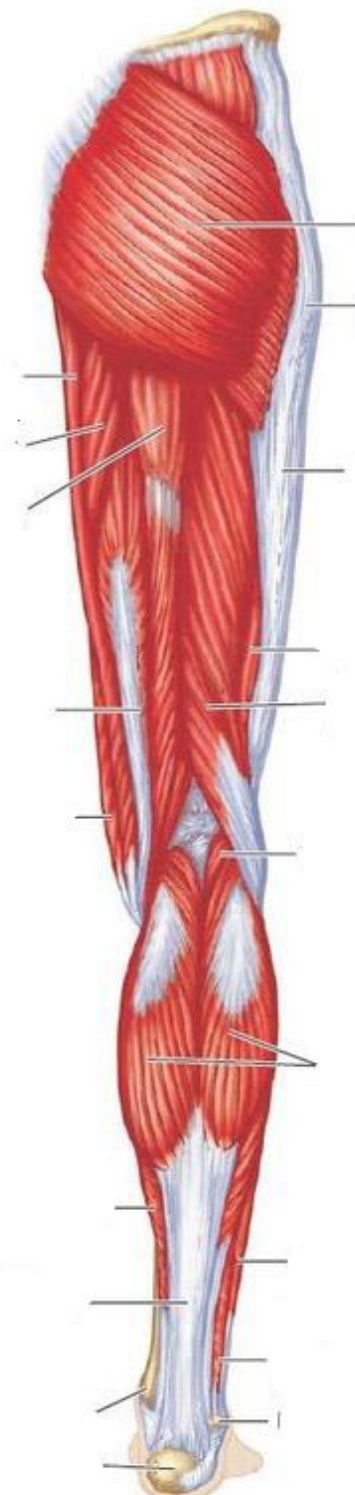

POSTERIOR

**Psoas minor** —

**Psoas major** —

**Iliacus** —

