# Lymphatic System

Lab Wall Chart

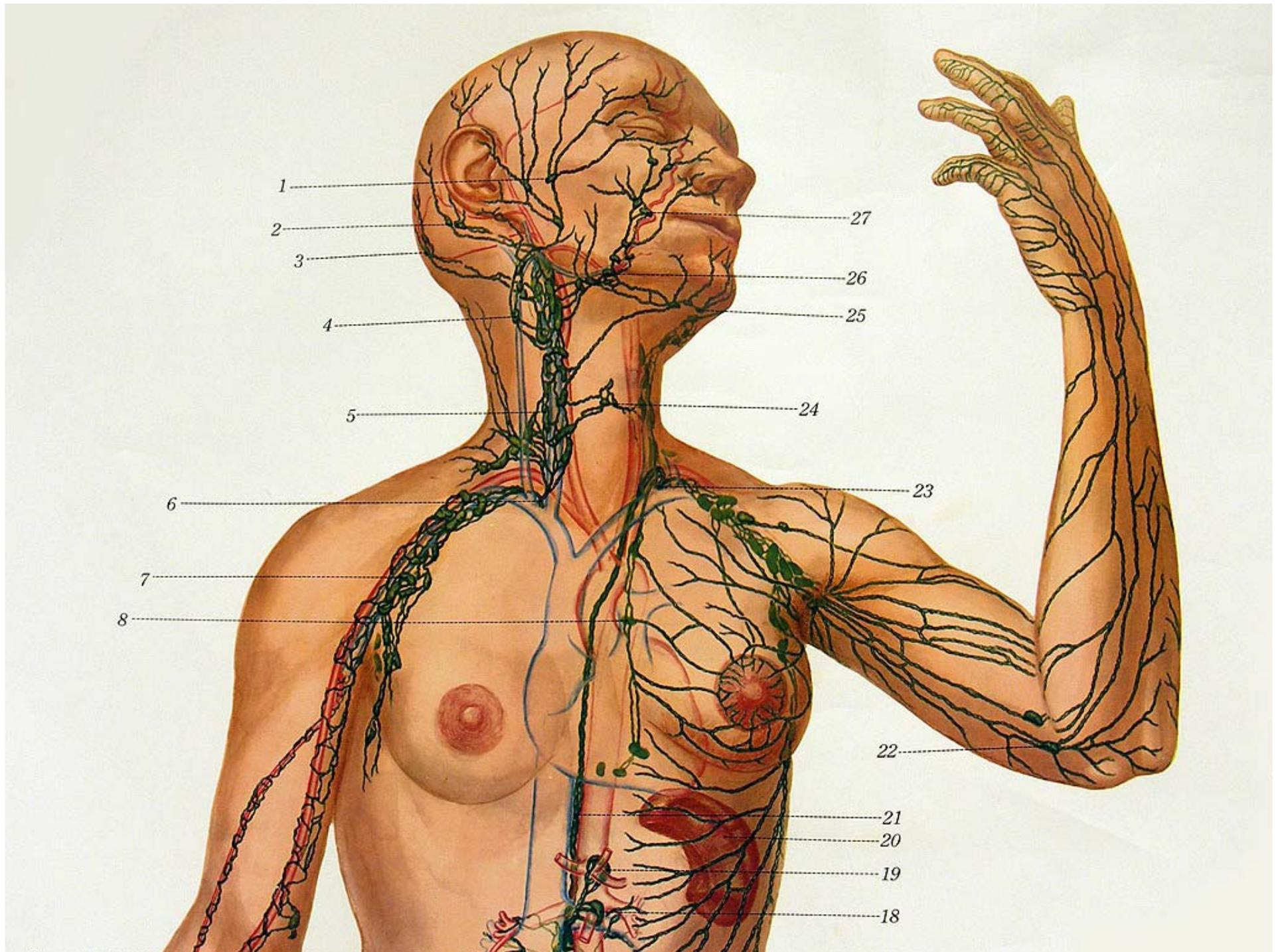

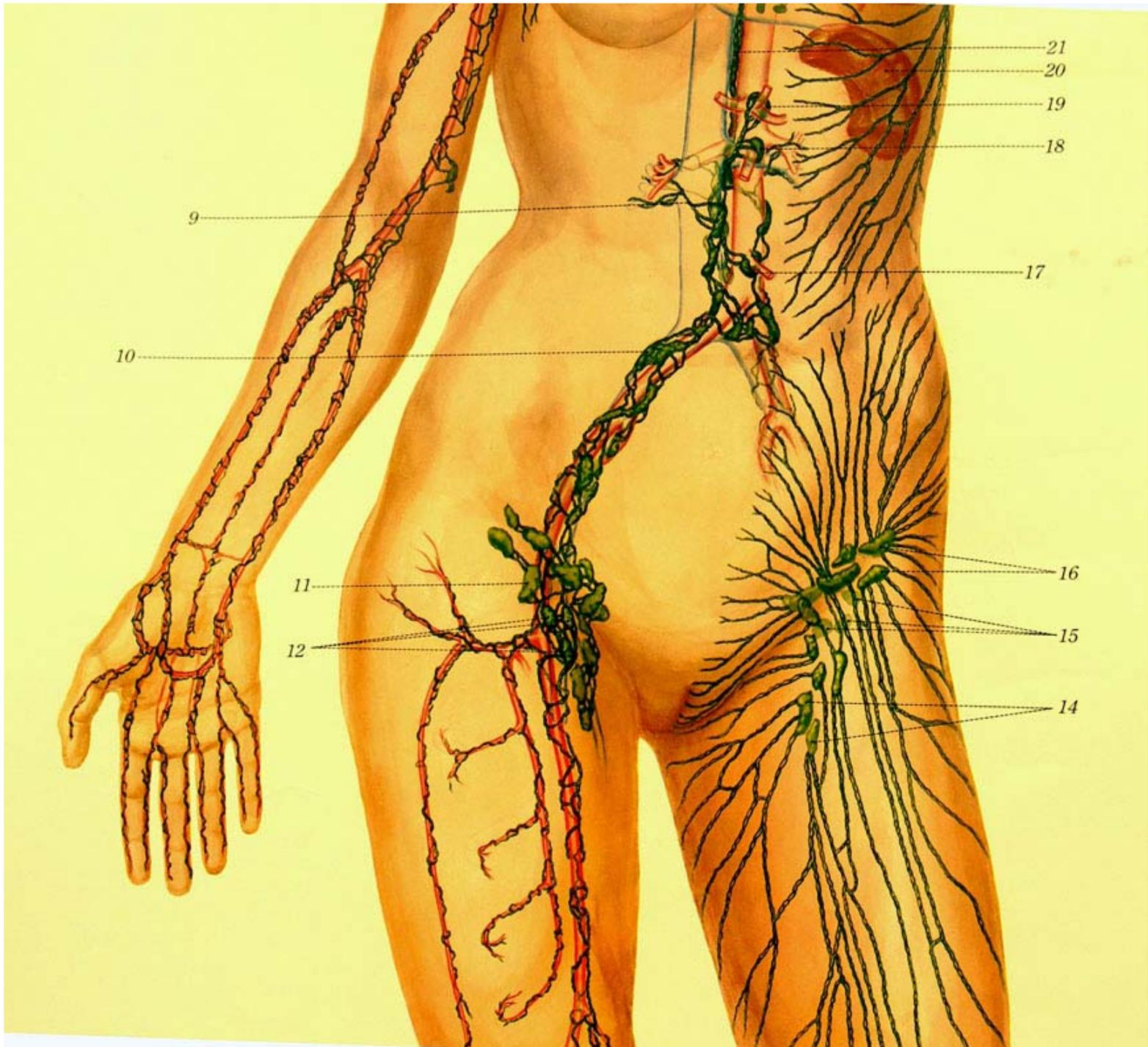

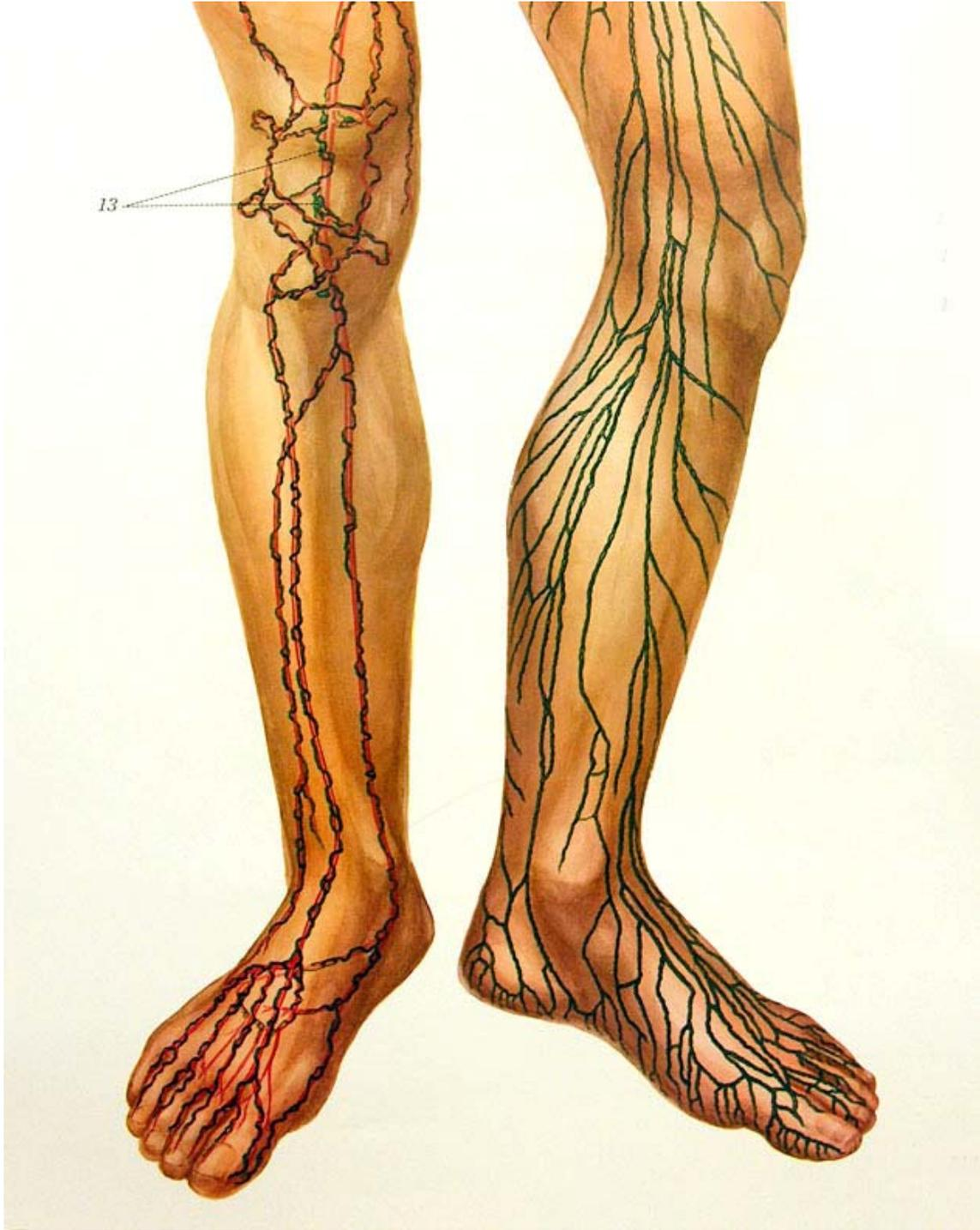

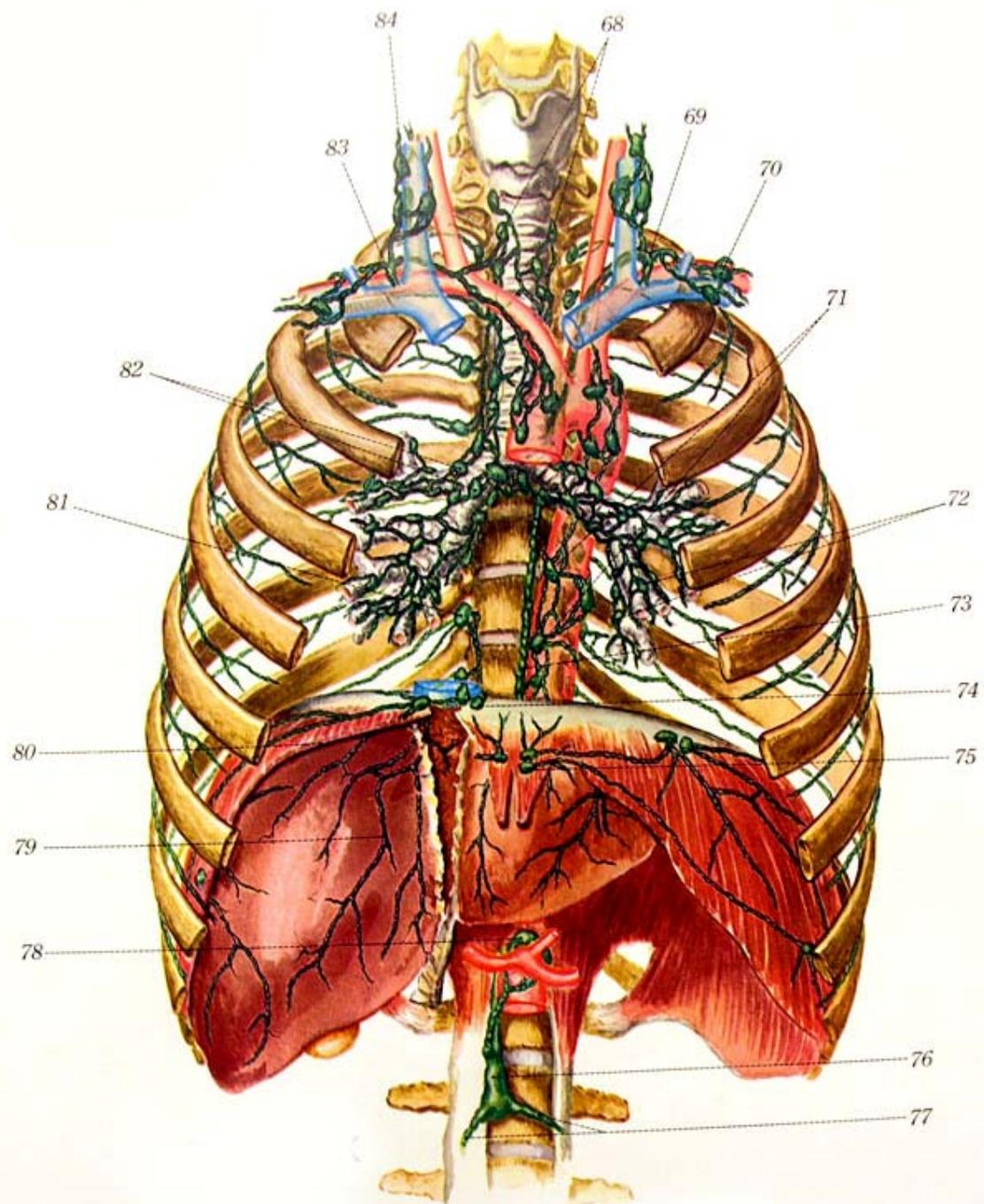

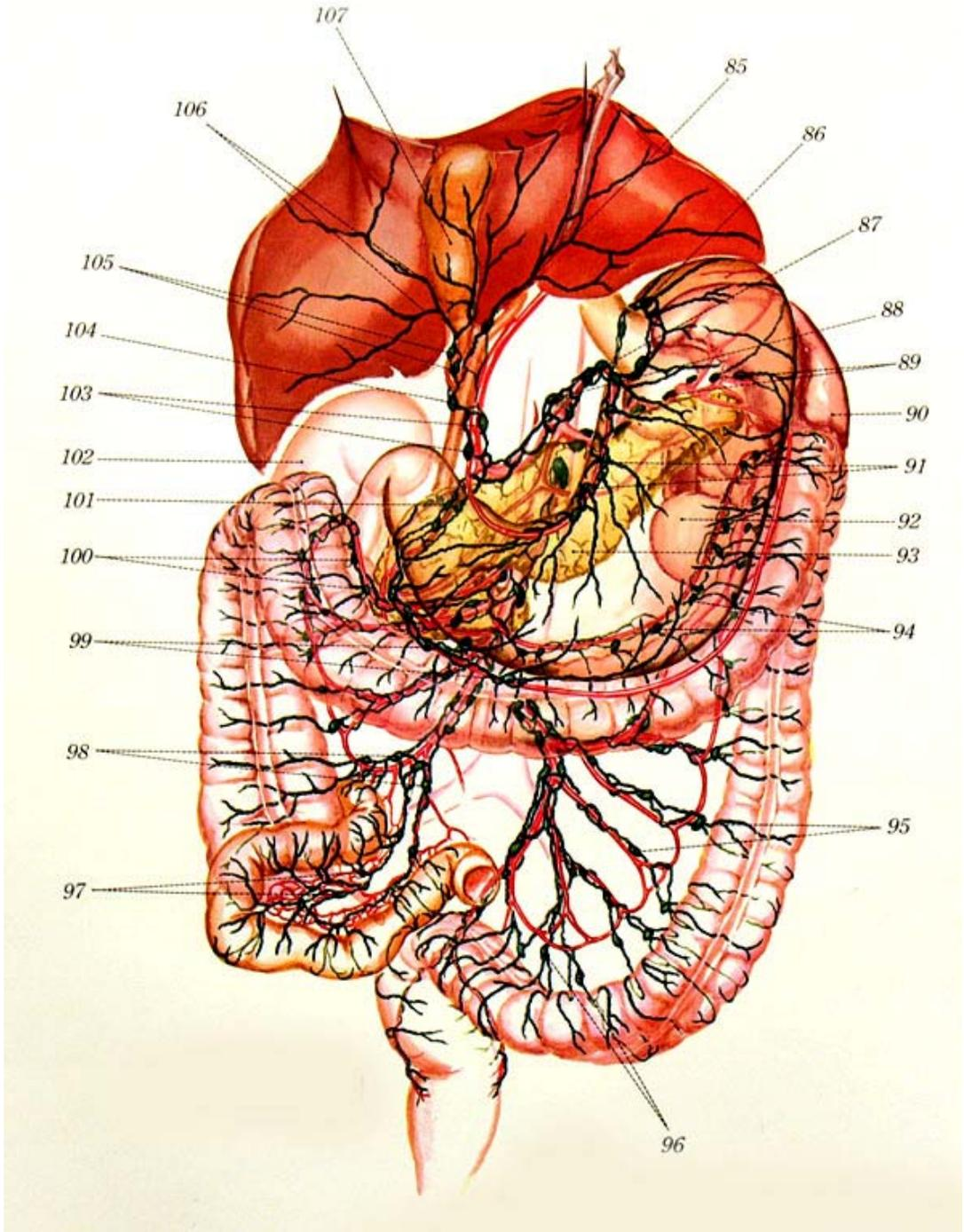

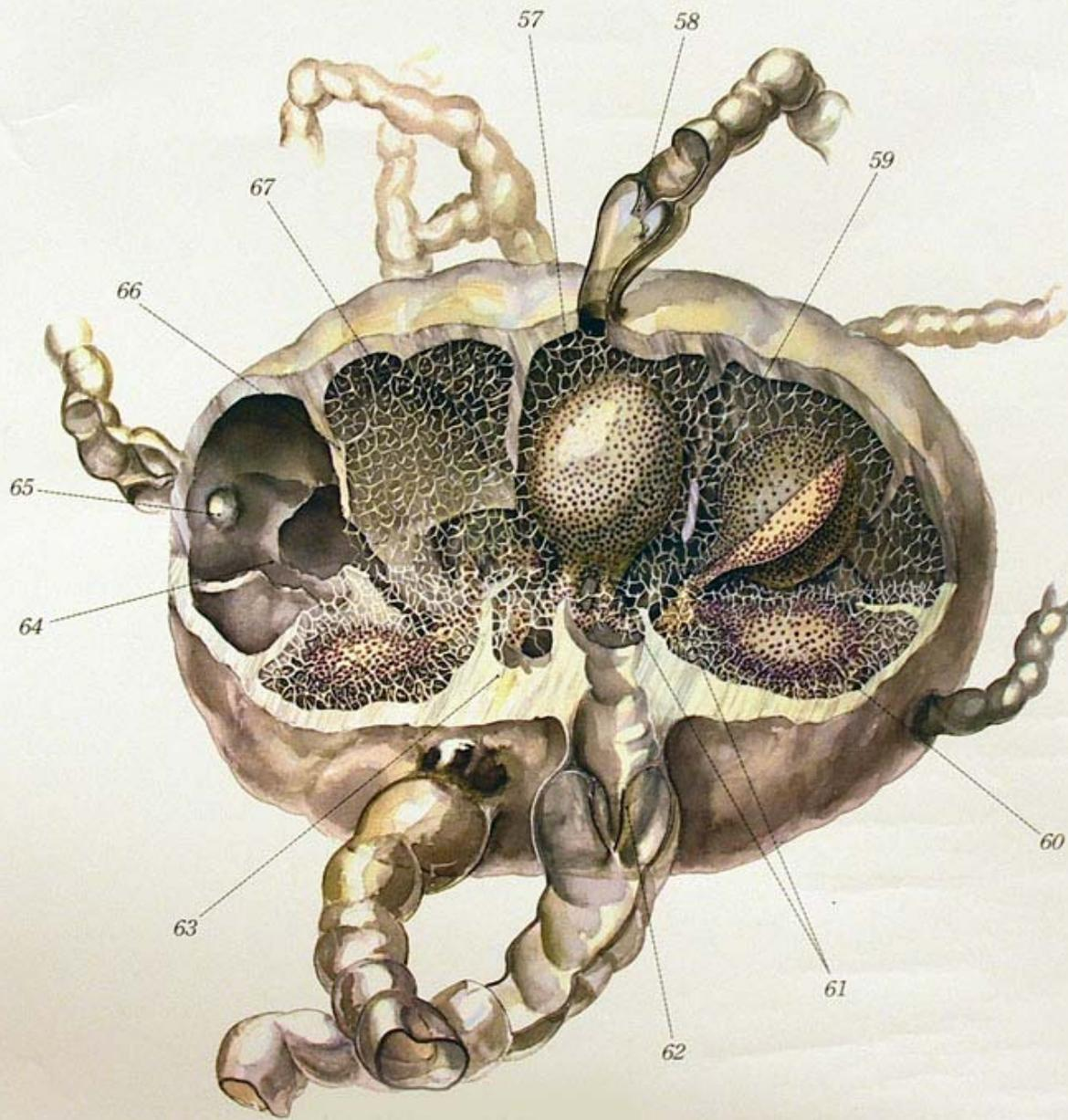

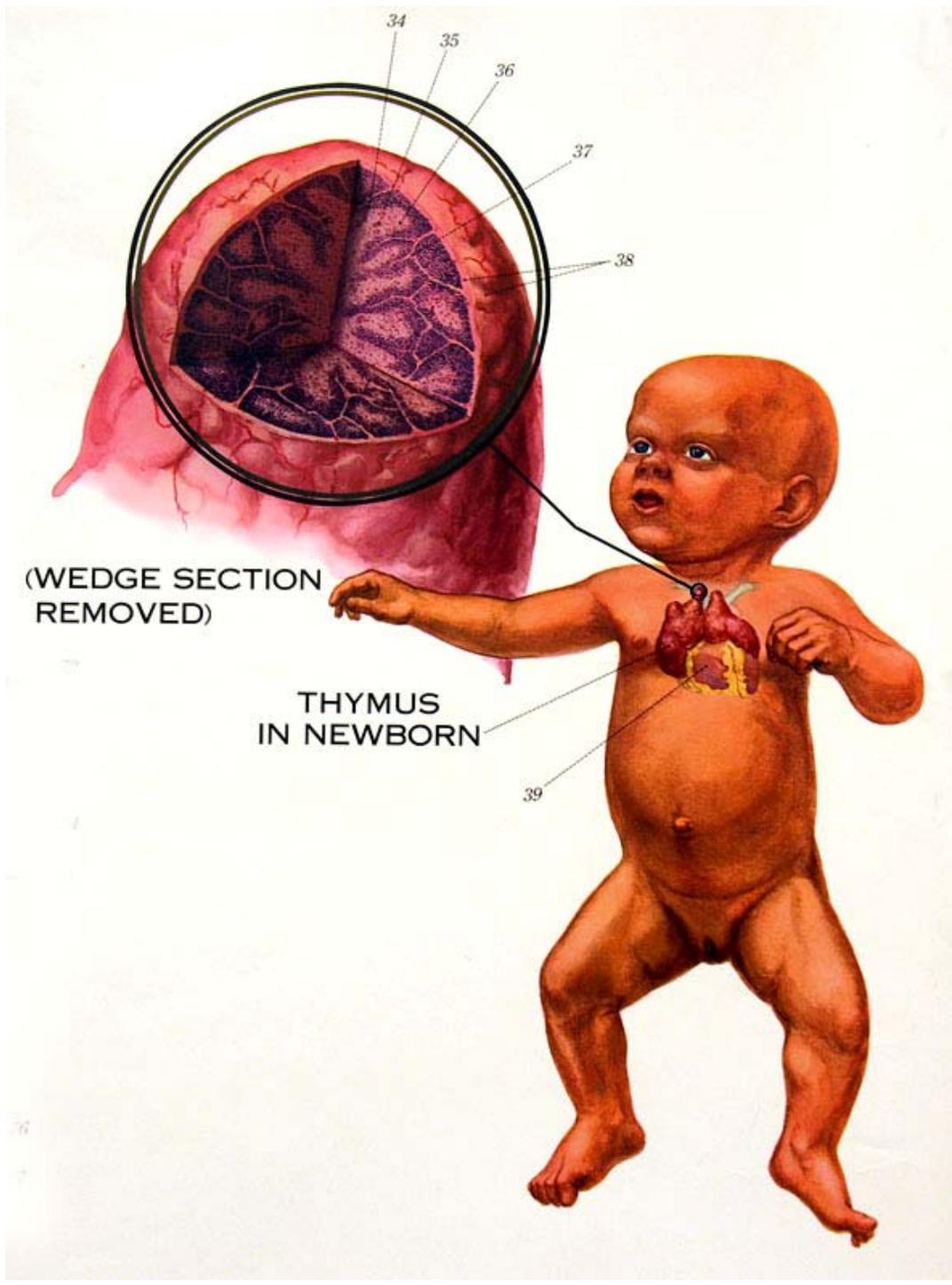

(WEDGE SECTION  
REMOVED)

THYMUS  
IN NEWBORN

39

