Muscles of the Chest and Back & Muscles of the Abdomen





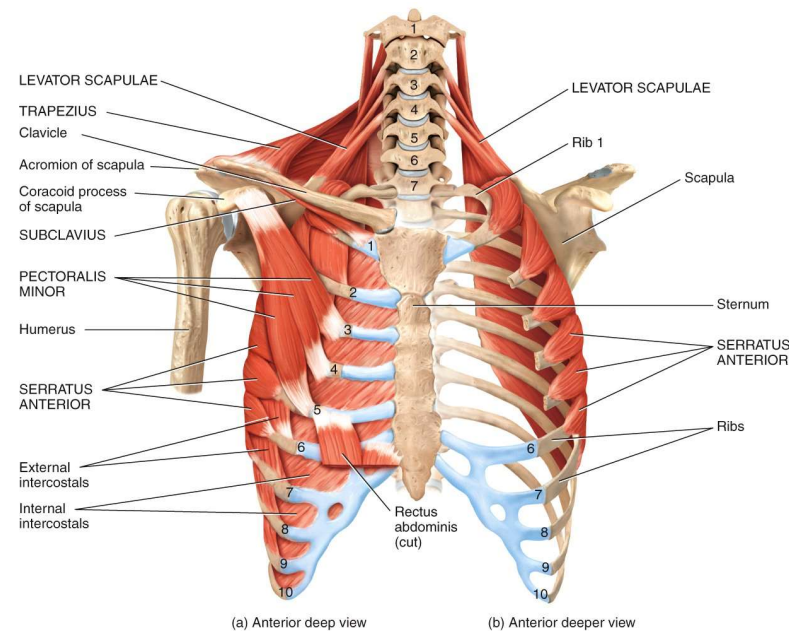

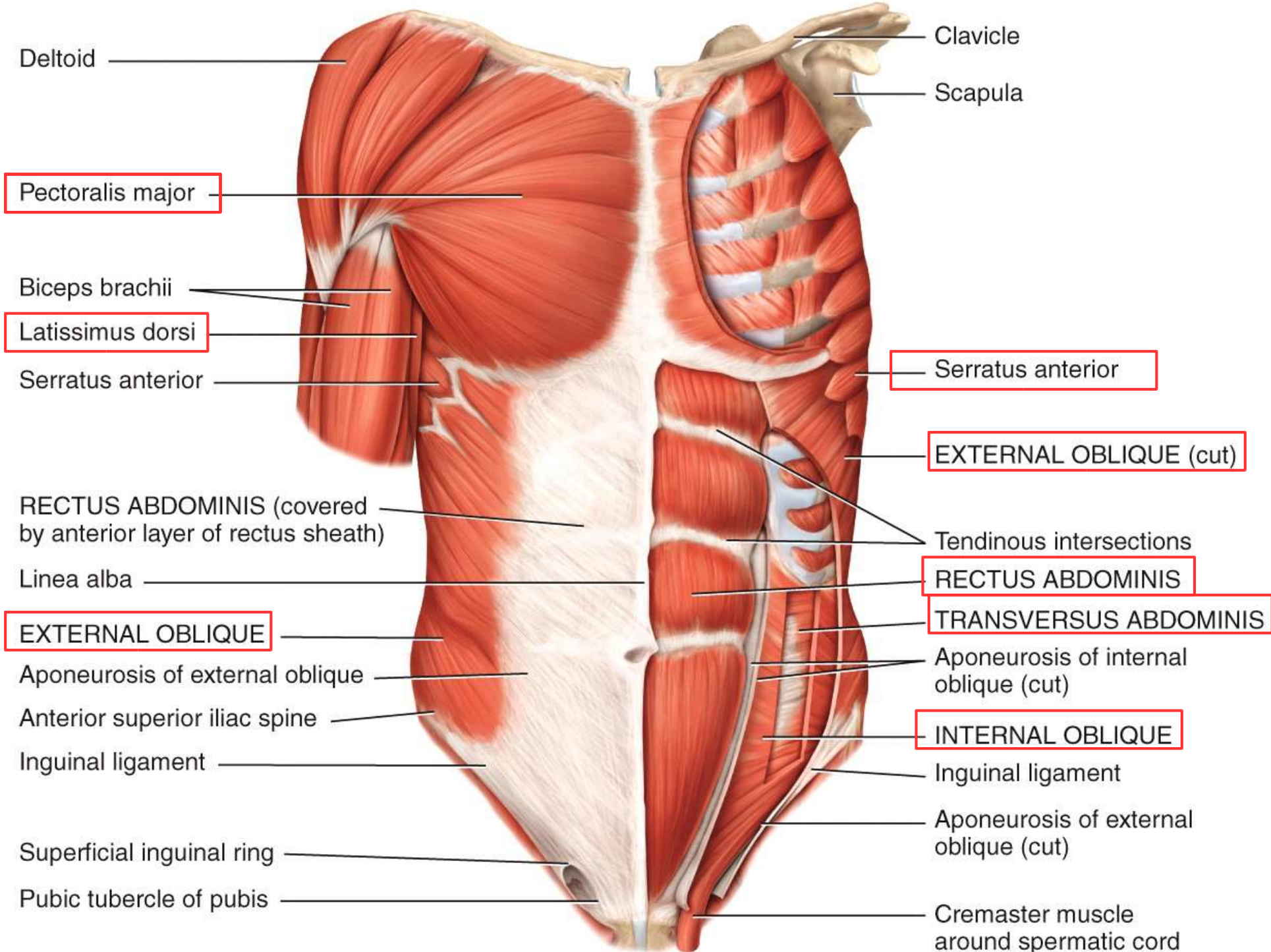

(a) Anterior superficial view

(b) Anterior deep view



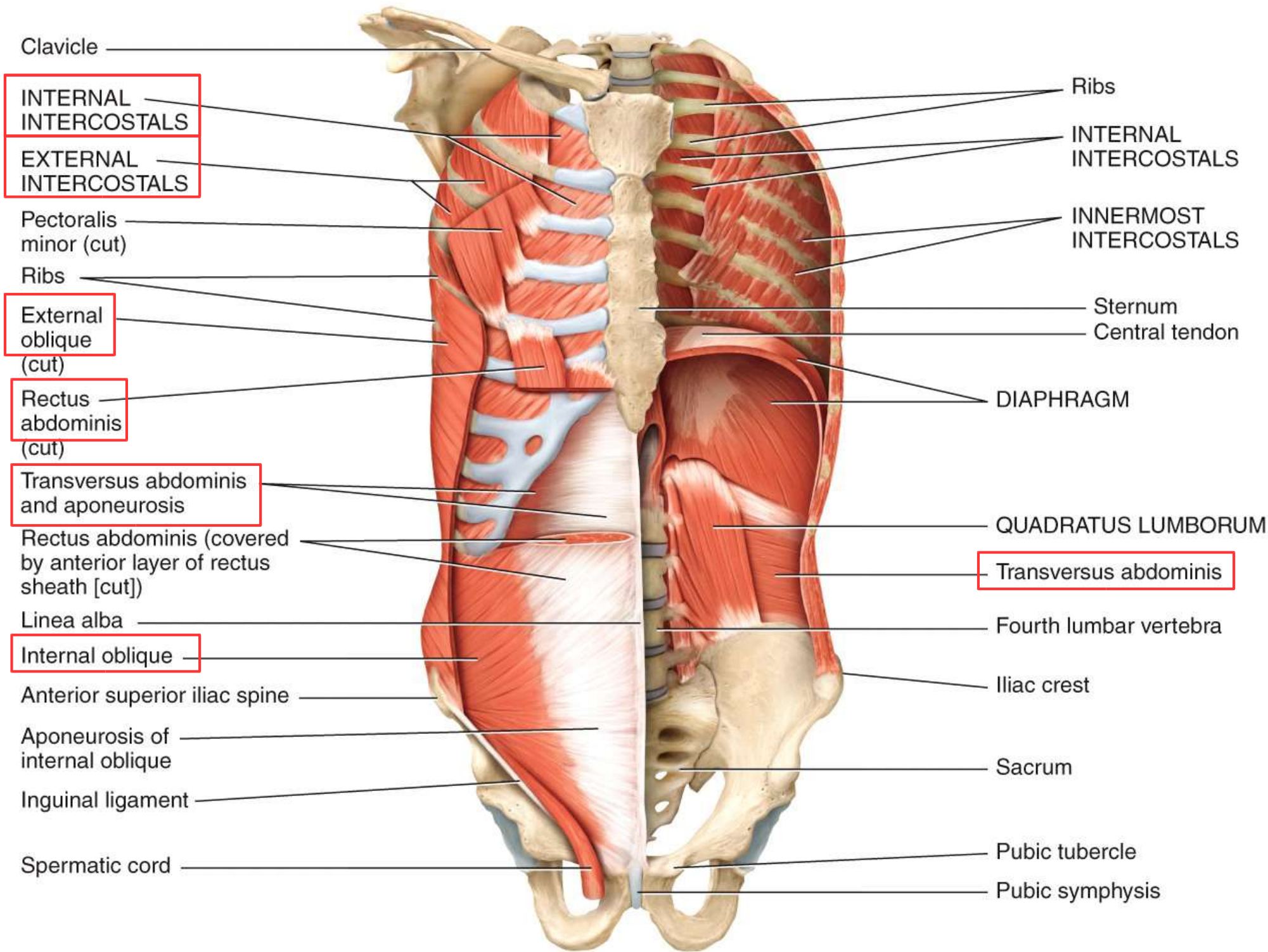

(a) Anterior superficial view

(b) Anterior deep view



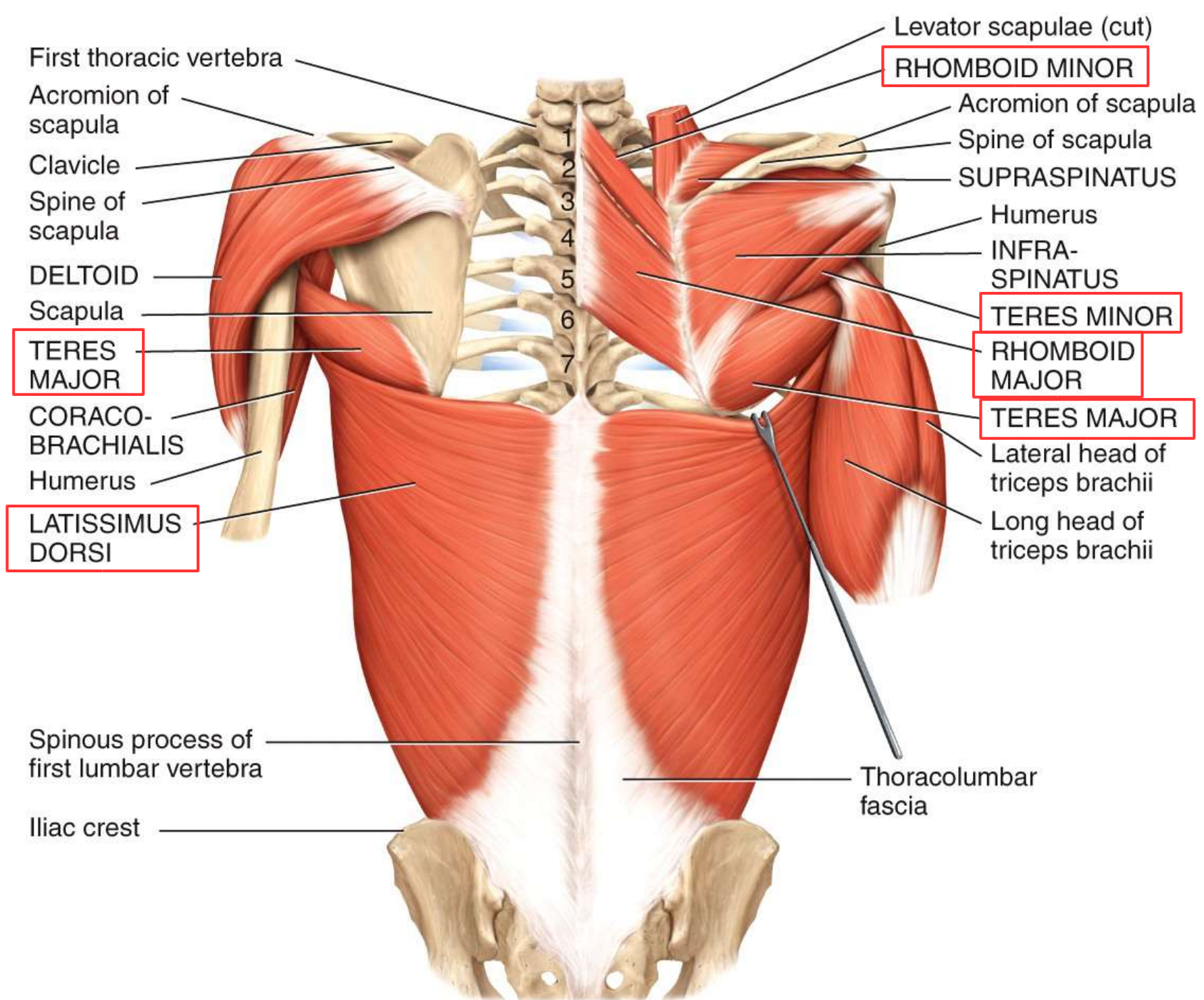

(b) Posterior view

(c) Posterior view

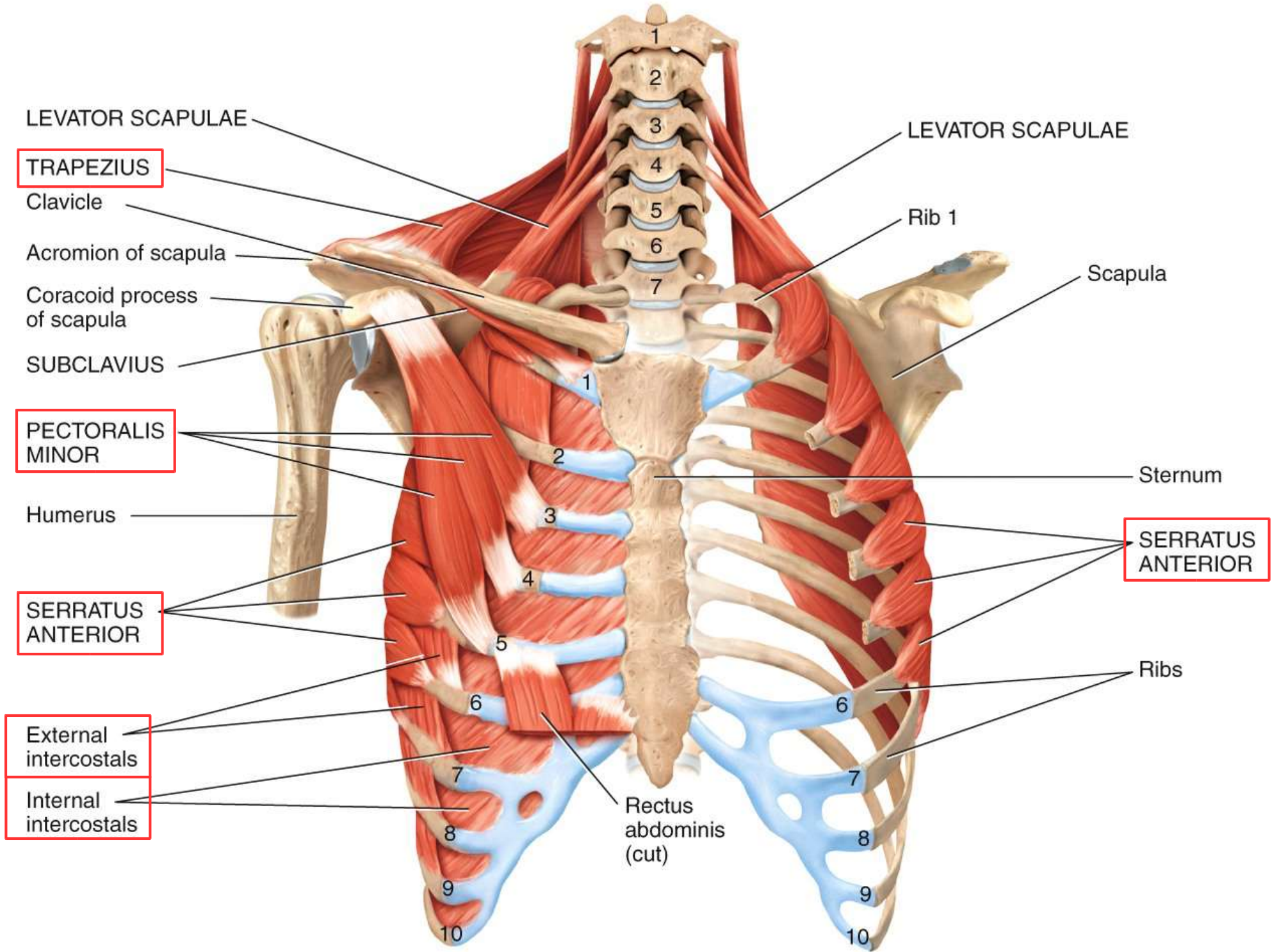

(a) Anterior deep view

(b) Anterior deeper view



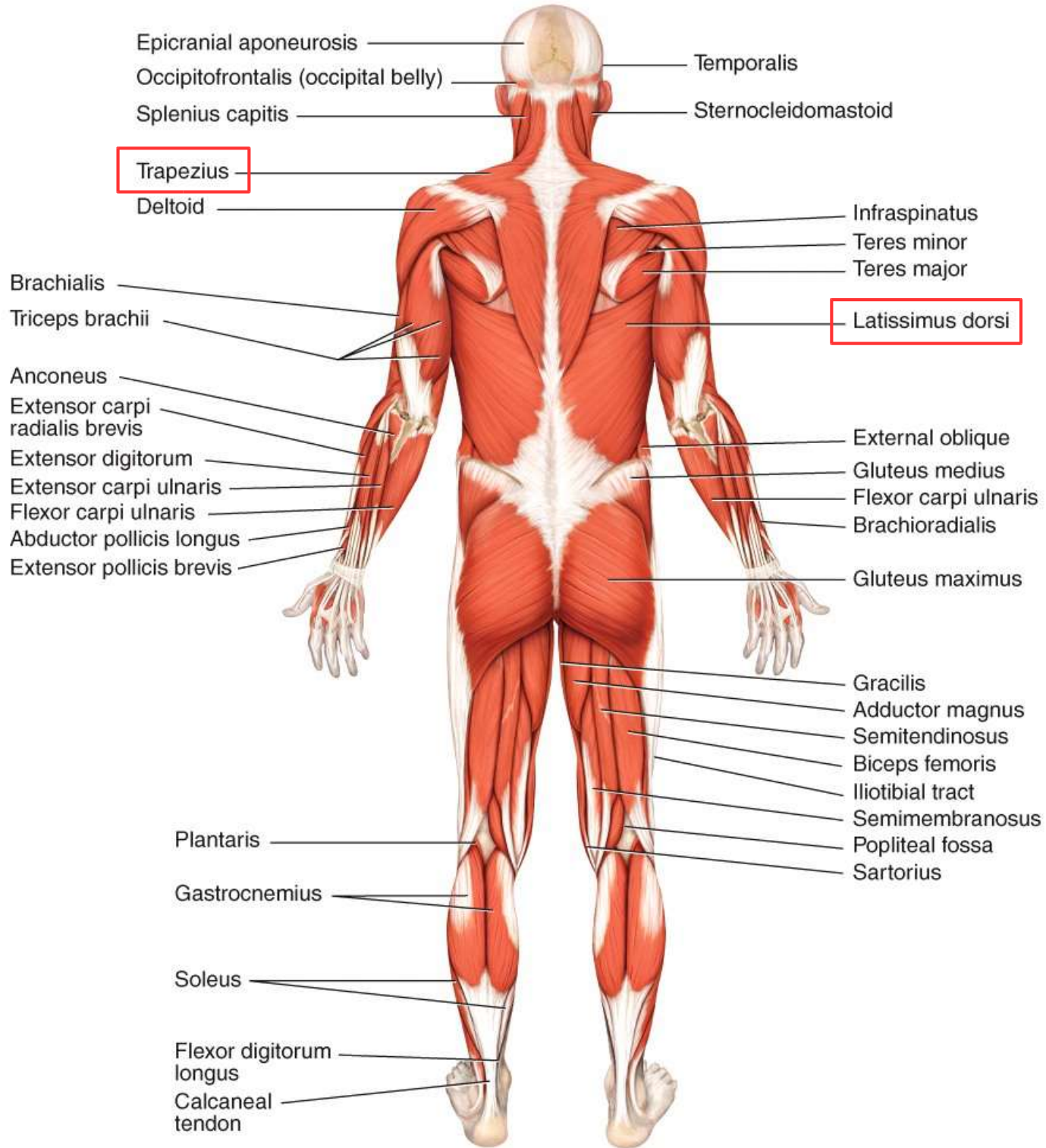

(b) Posterior view



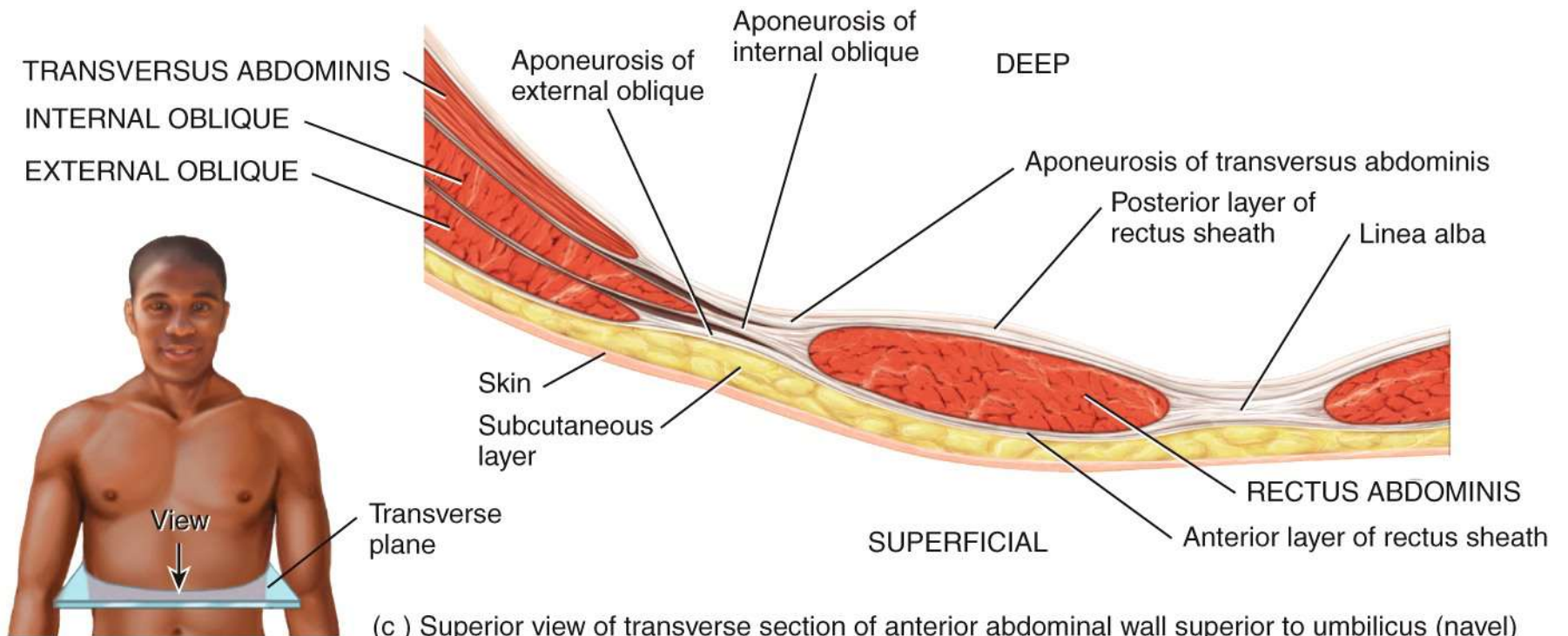

(c) Superior view of transverse section of anterior abdominal wall superior to umbilicus (navel)