Muscles of the Face and Neck





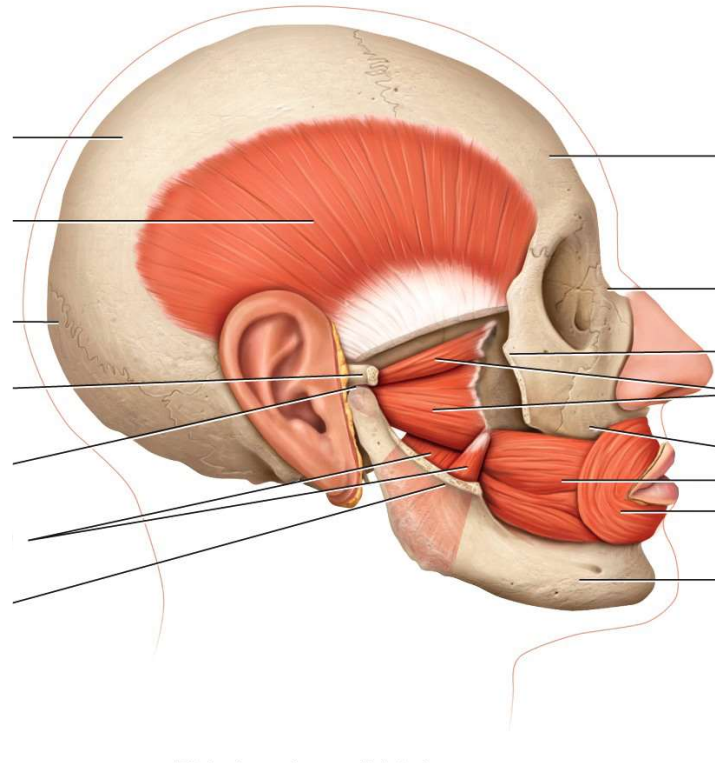

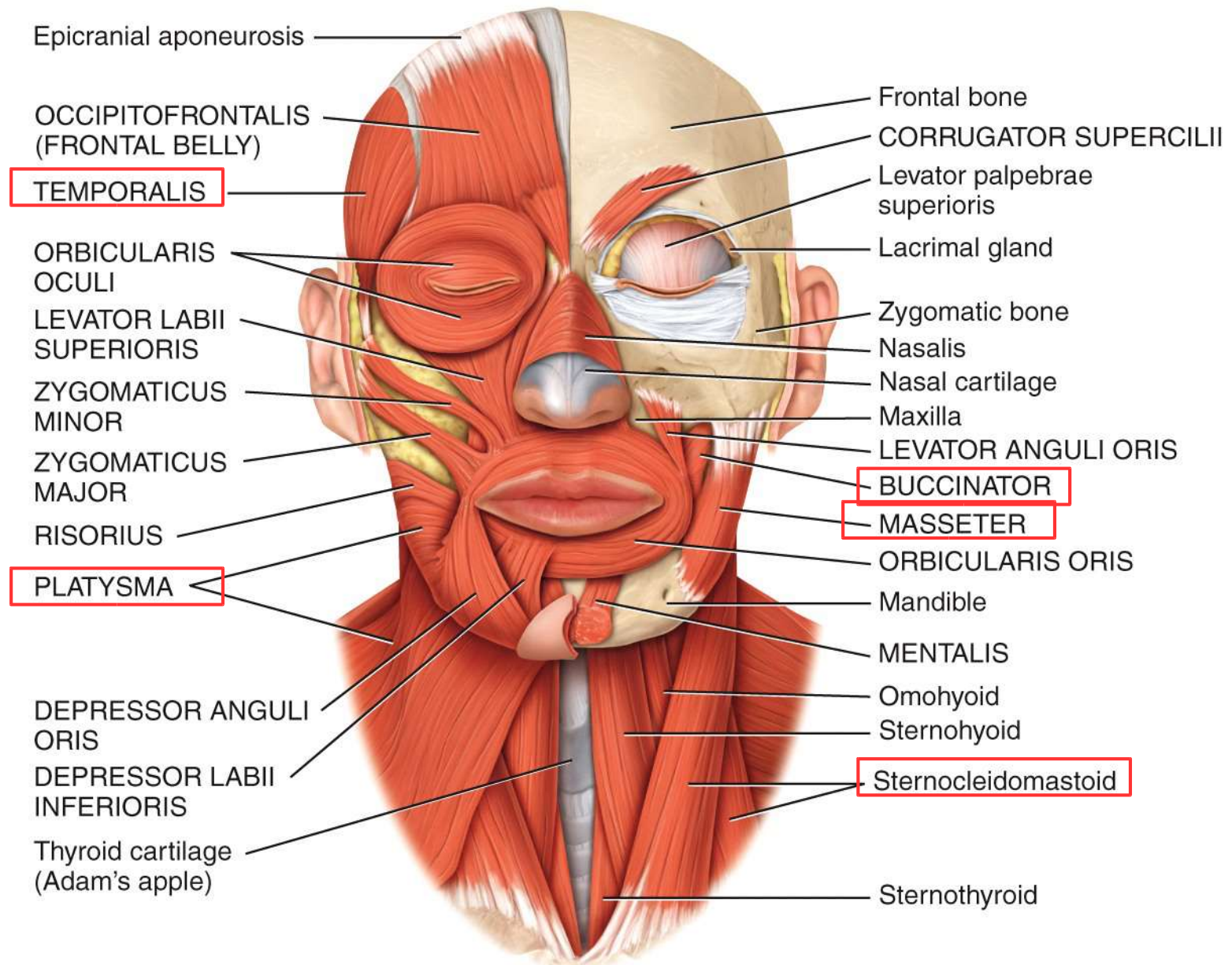

(a) Anterior superficial view

(b) Anterior deep view

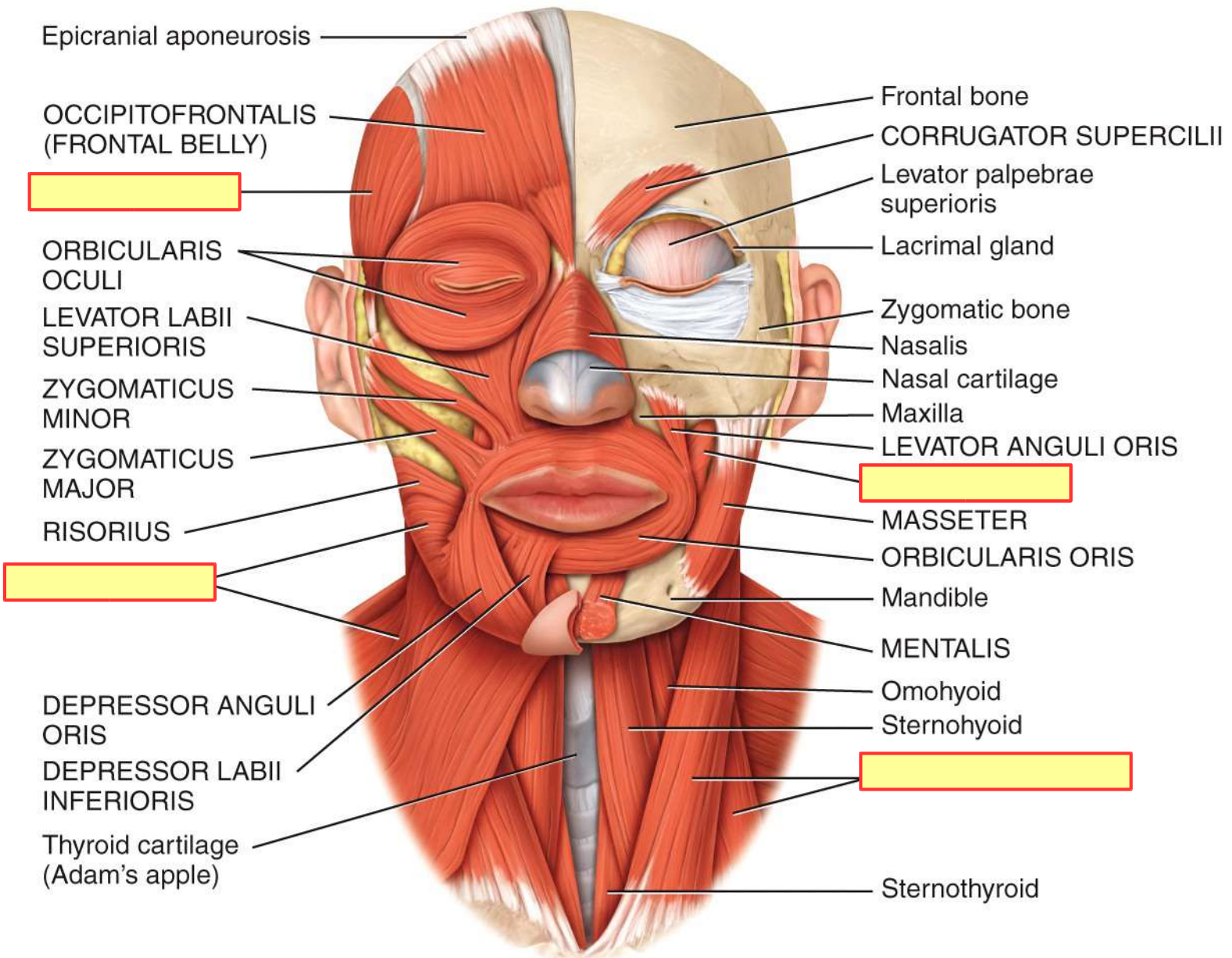

(a) Anterior superficial view

(b) Anterior deep view



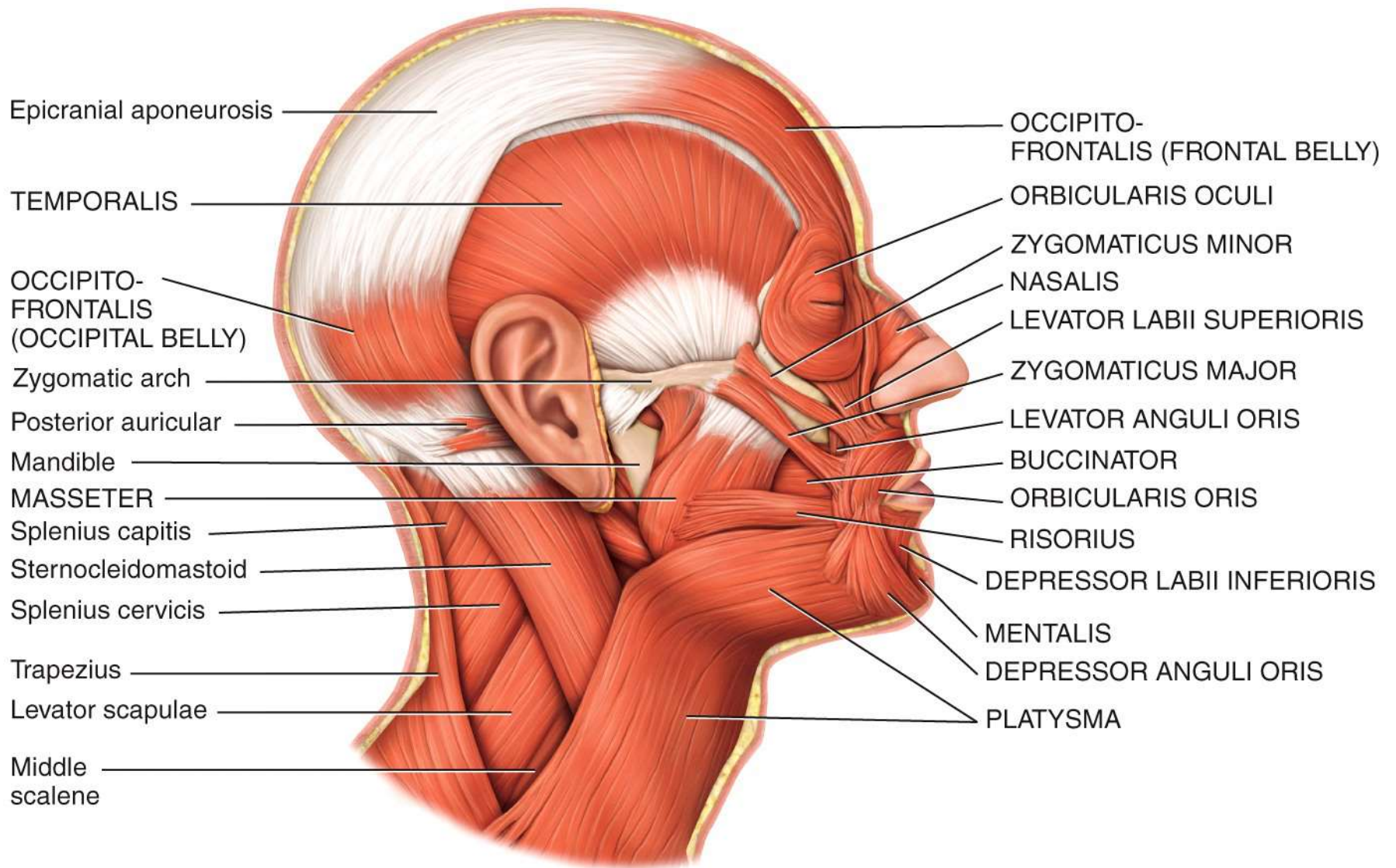

(c) Right lateral superficial view



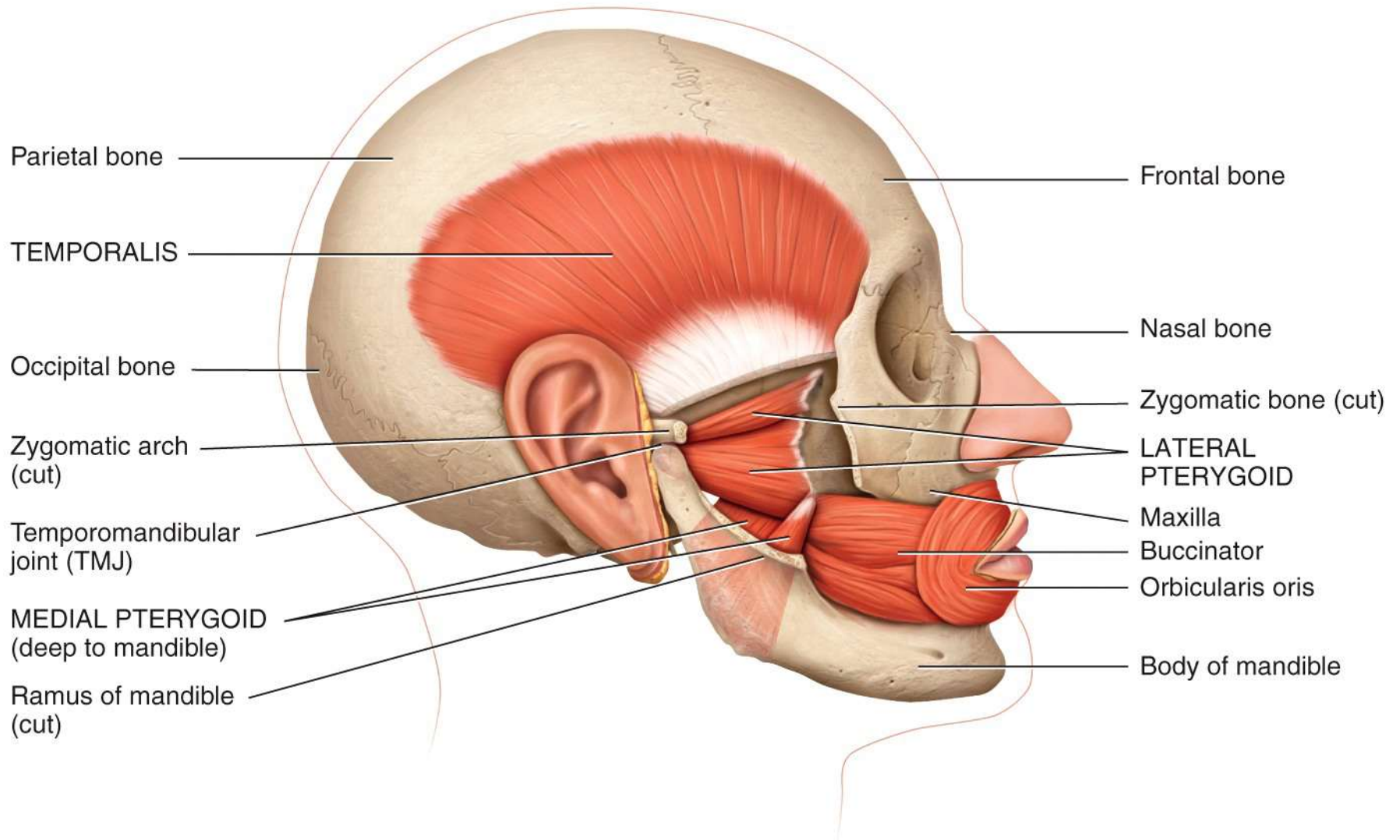

Right lateral superficial view



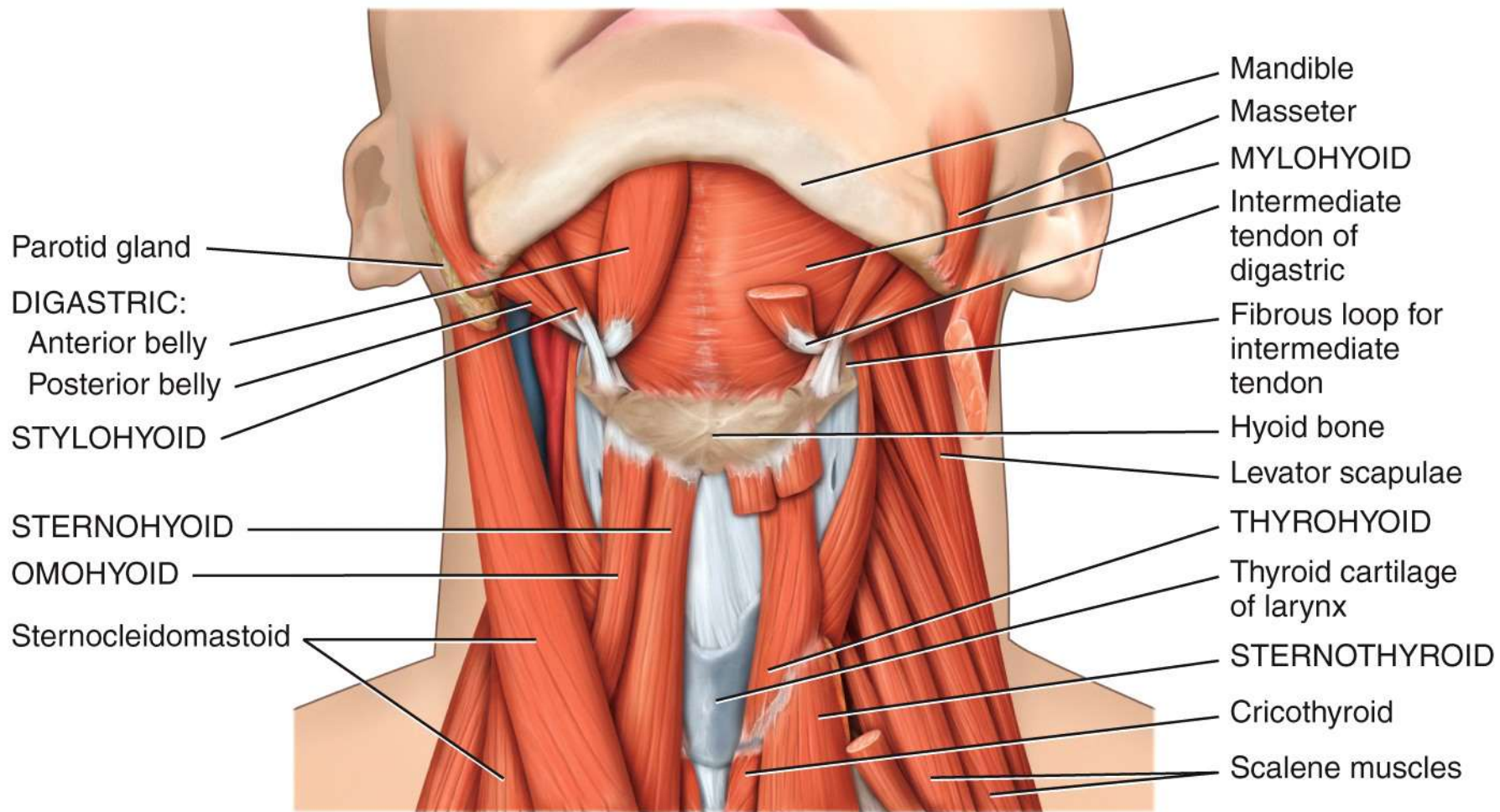

(a) Anterior superficial view

(b) Anterior deep view