# Muscles of the Shoulder & Muscles of the Upper Limb



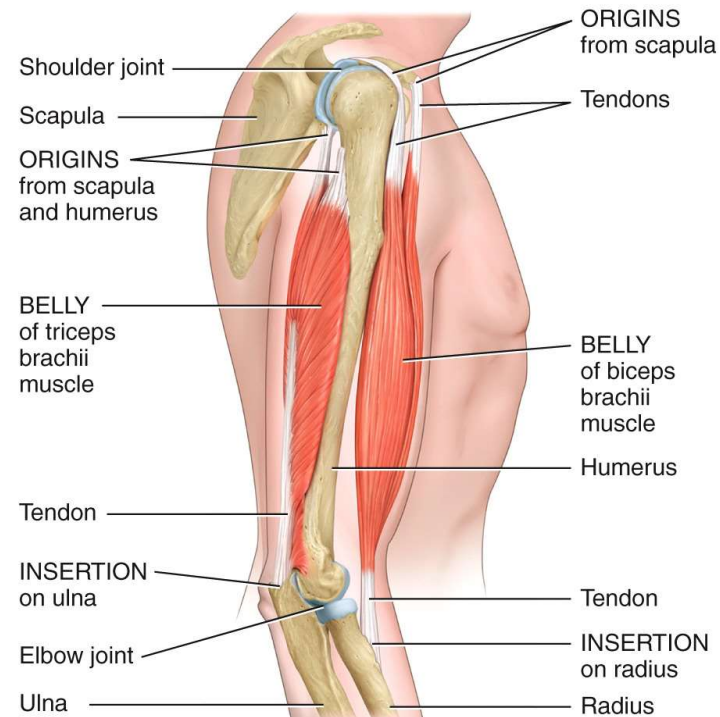

(a) Origin and insertion of a skeletal muscle



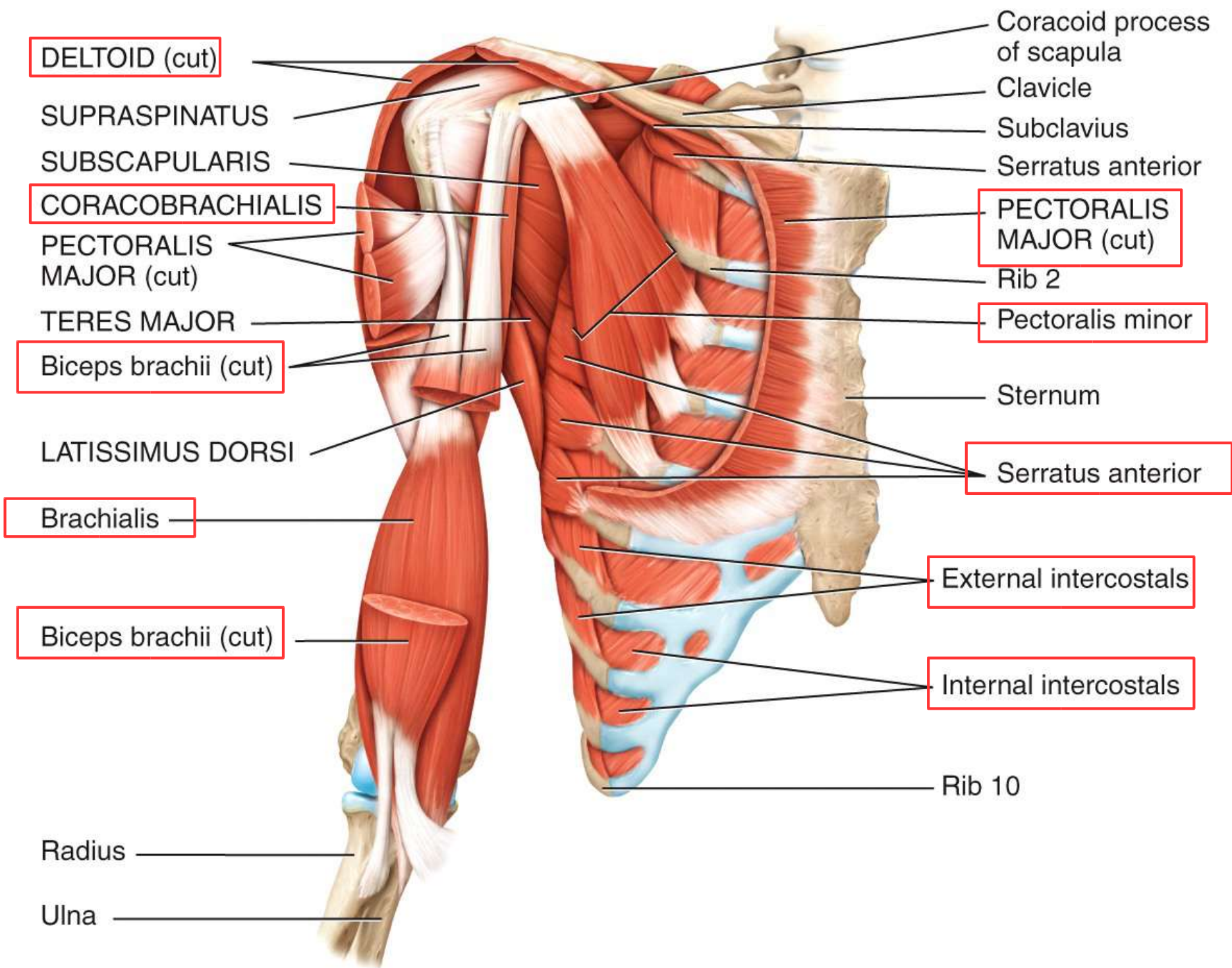

(a) Anterior deep view



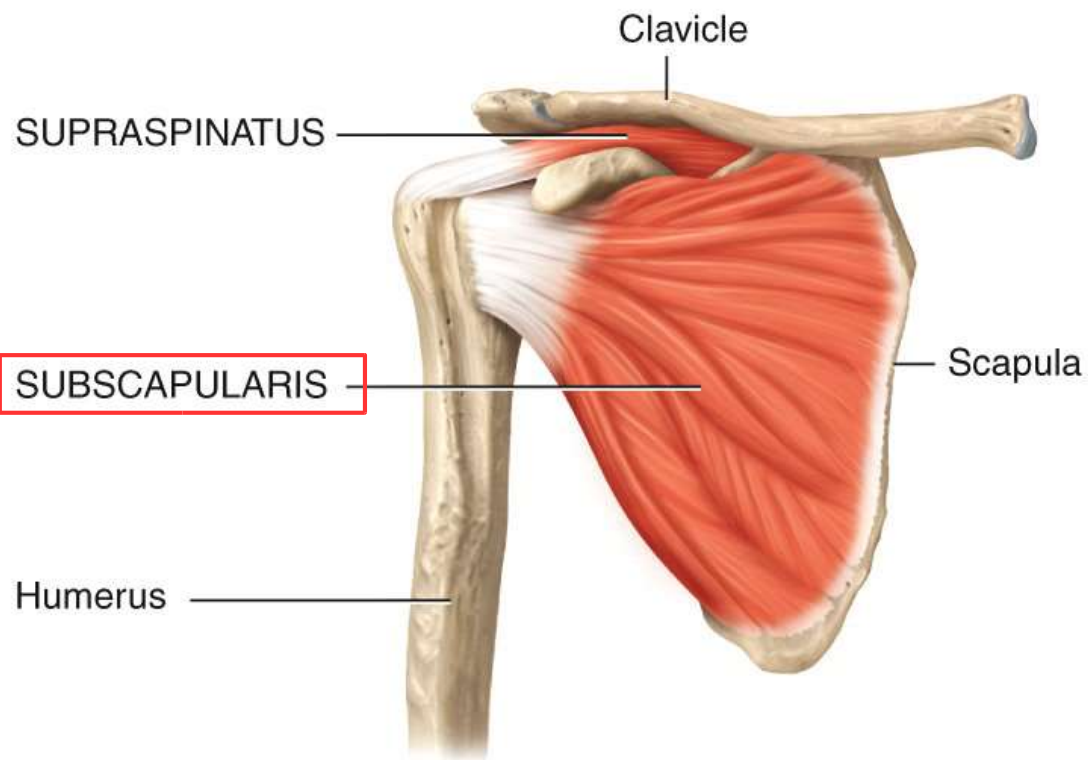

(d) Anterior deep view

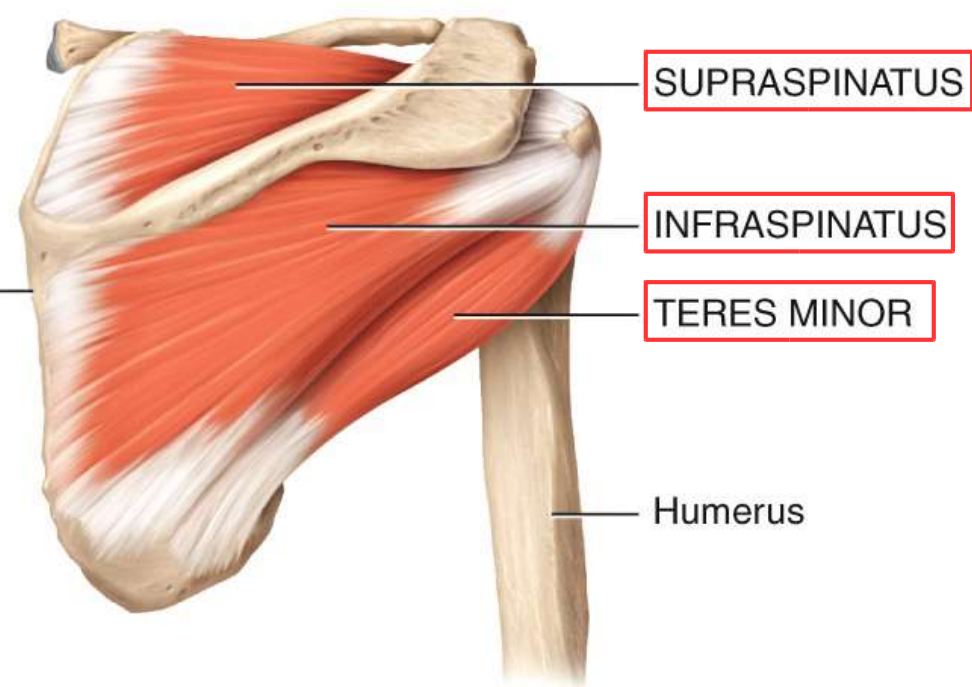

(e) Posterior deep view

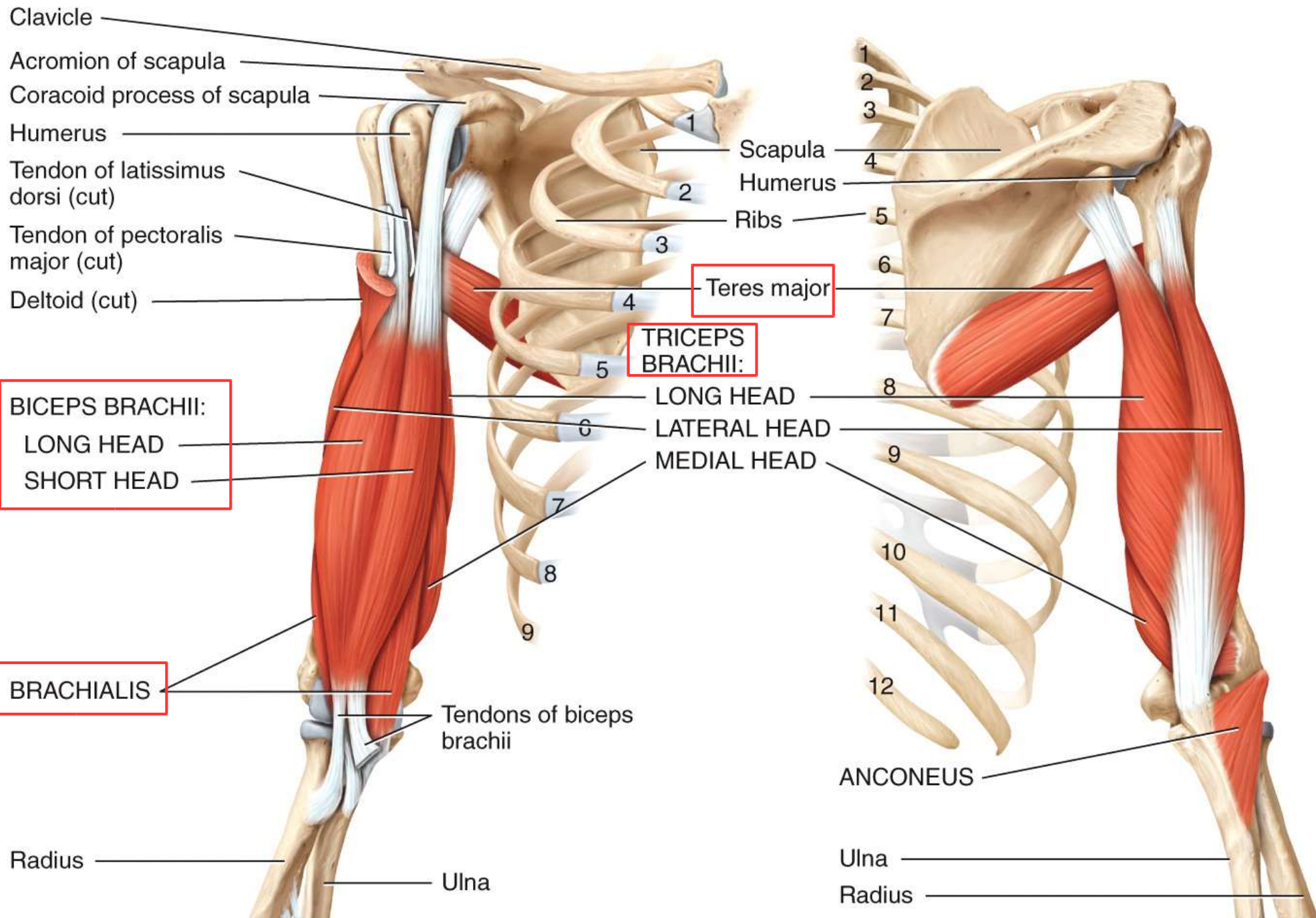

(a) Anterior view

(b) Posterior view



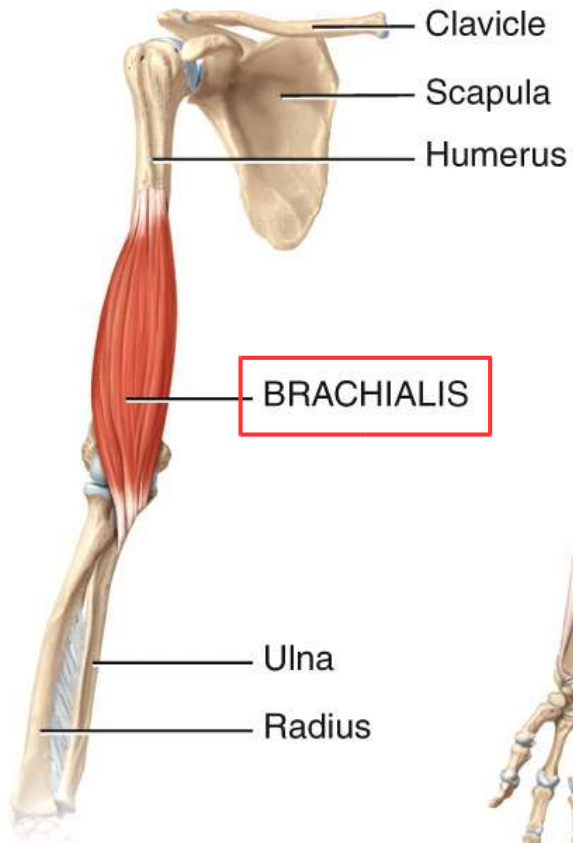

Anterior deep view



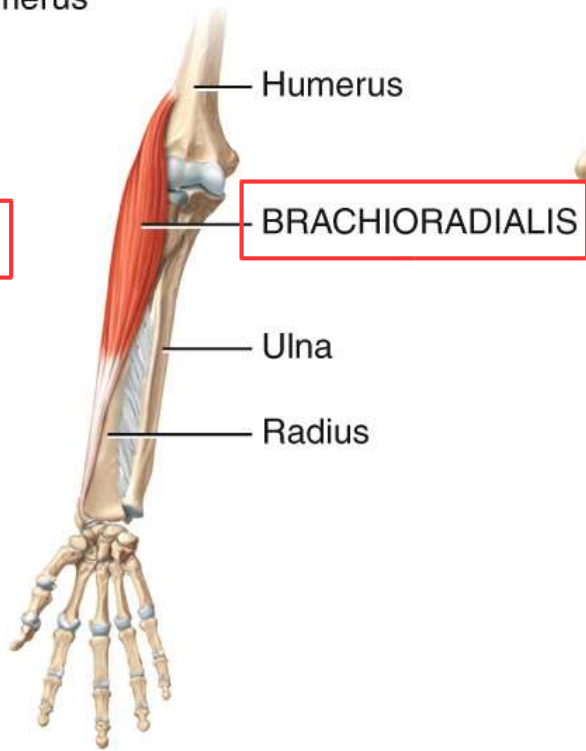

Anterior deep view

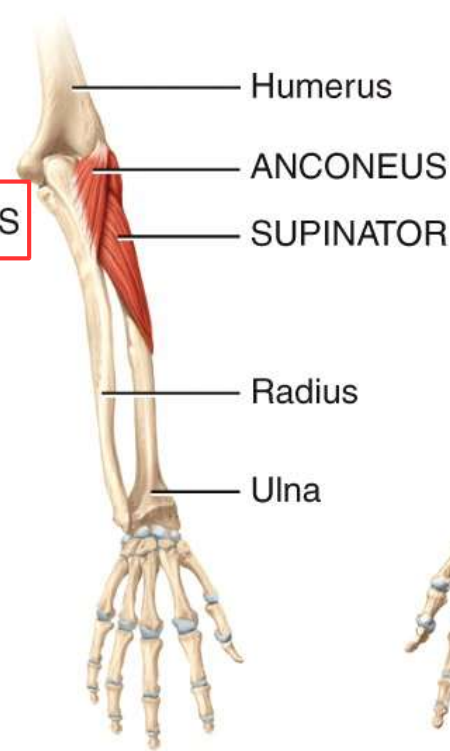

Posterior deep view



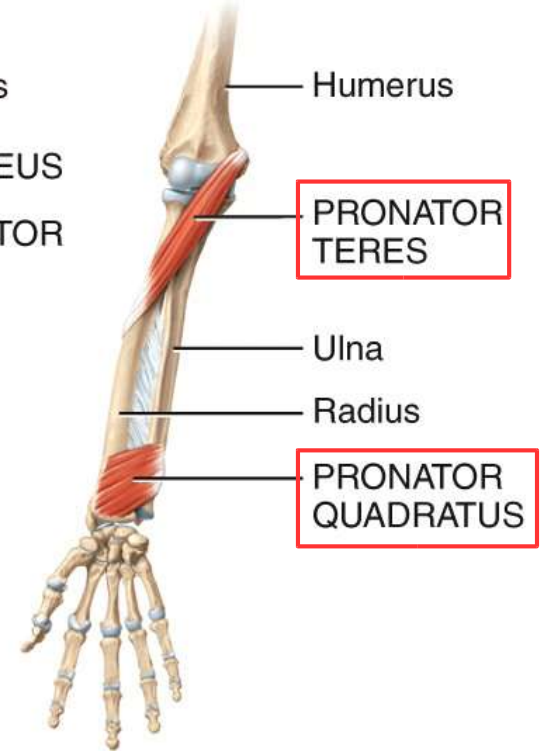

Anterior deep view

(d) Isolated muscles



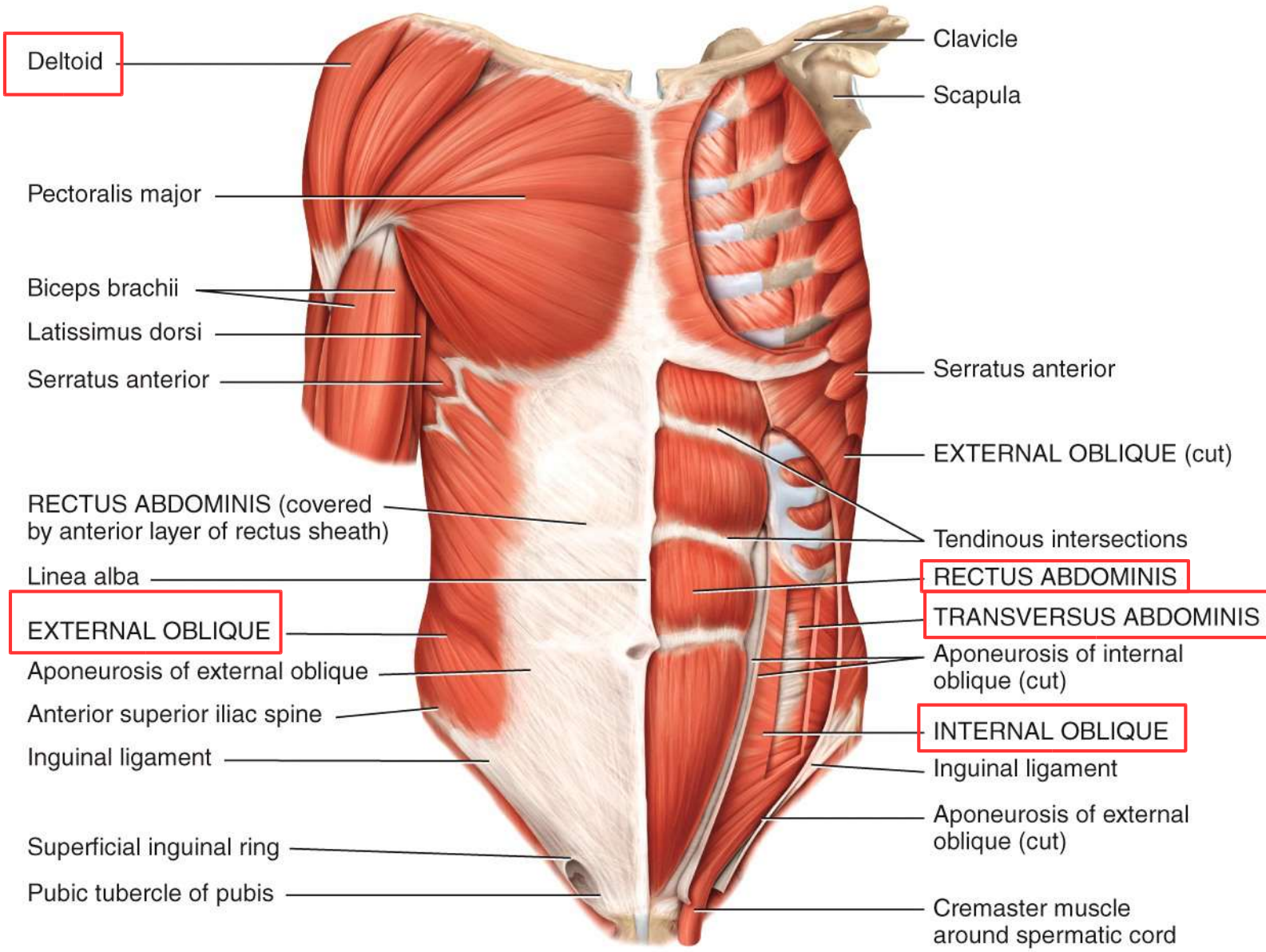

(a) Anterior superficial view

(b) Anterior deep view





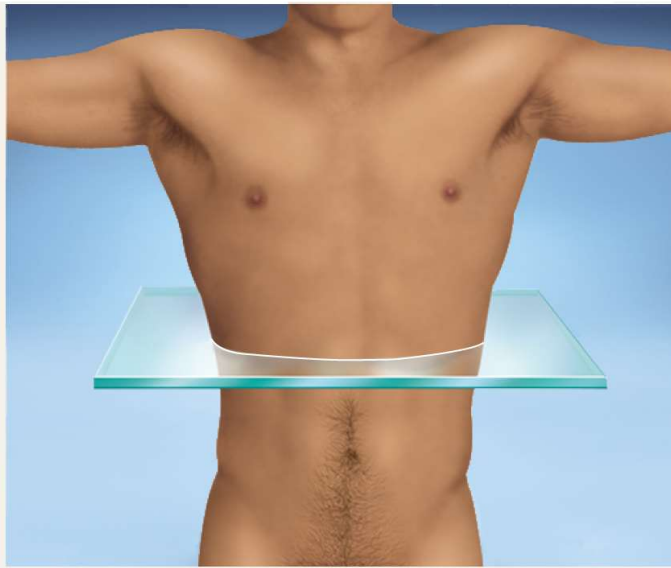

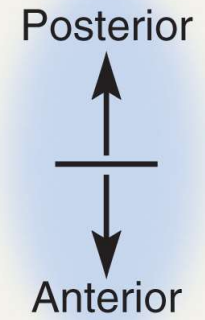

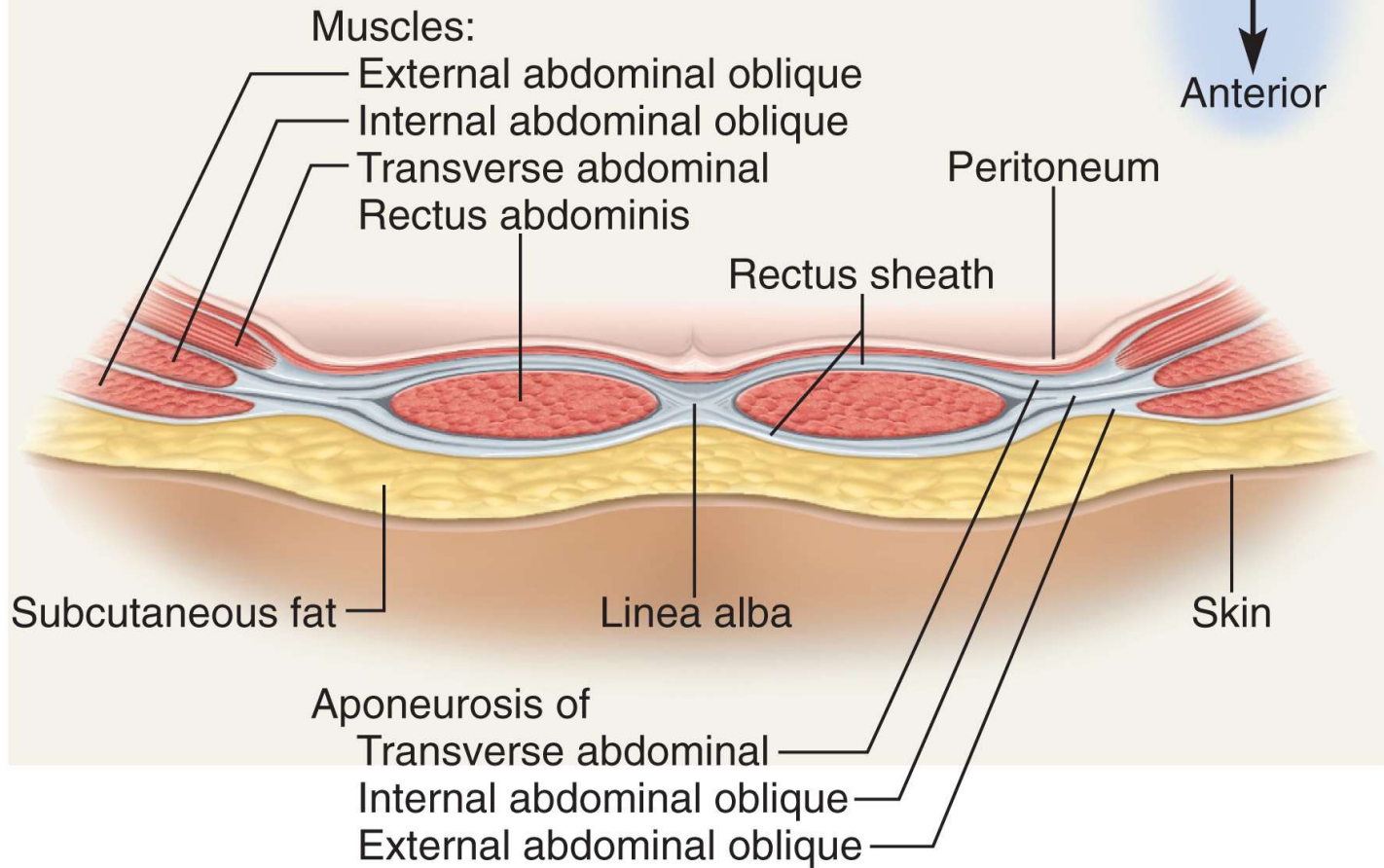

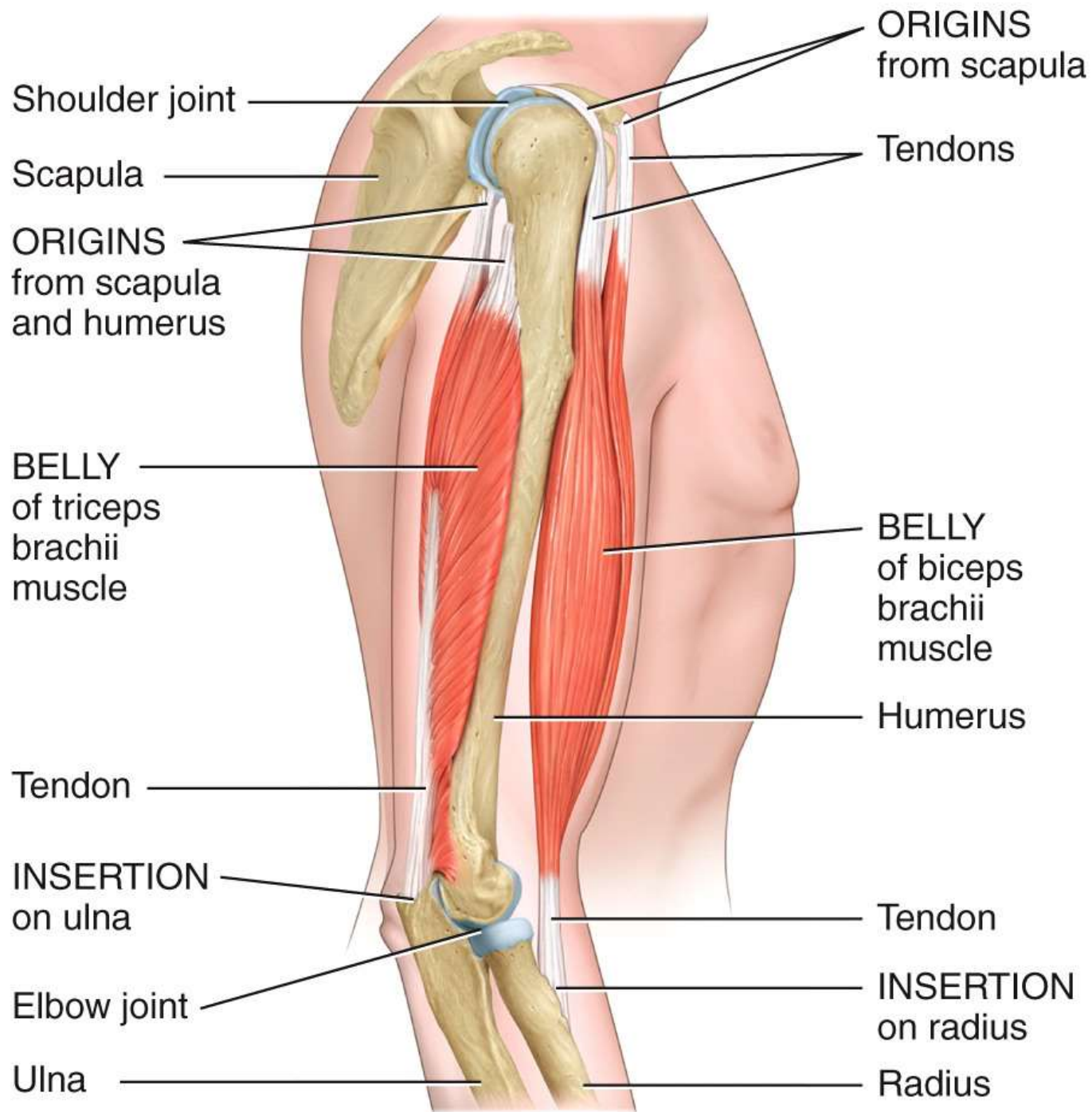

(a) Origin and insertion of a skeletal muscle





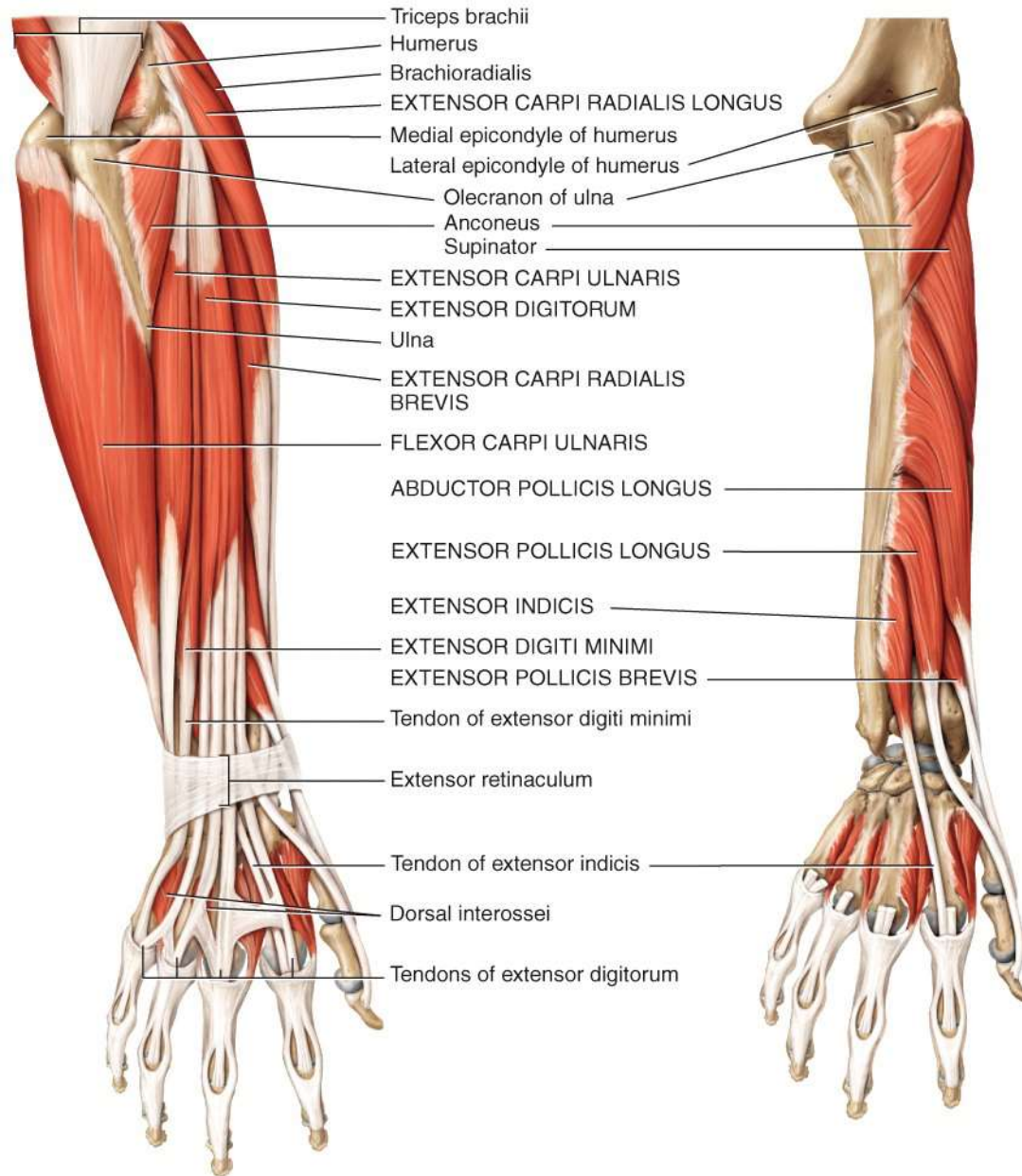

(d) Posterior superficial view

(e) Posterior deep view